



## **Images in Infectious Diseases**

## A Rare Cause of Fever of Unknown Origin: Amoebic Liver Abscess

Serdar Aslan<sup>[1]</sup>, Tümay Bekci<sup>[1]</sup> and Ramazan Orkun Önder<sup>[1]</sup>

[1]. Giresun University, Faculty of Medicine, Department of Radiology, Giresun, Turkey.

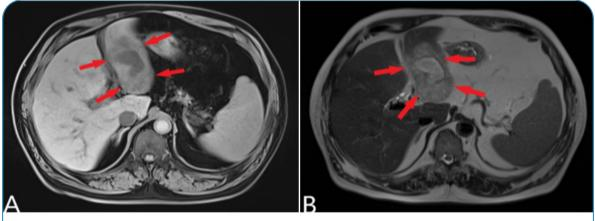

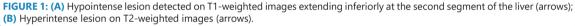

A 68-year-old man presented to our emergency department with complaints of malaise and fever. His medical history was unremarkable, except for arterial hypertension and tap water use. His body temperature was 37.9 °C, and physical examination revealed tenderness in the upper right quadrant upon palpation. Laboratory tests showed elevated levels of C-reactive protein (CRP) (212 mg/L), white blood cells (14.3  $\times$  10<sup>9</sup>/L), and erythrocyte sedimentation rate (ESR) (88 mm/h). The patient was admitted with an initial diagnosis of a fever of unknown origin. Ultrasonography revealed a solitary hypoechoic lesion with cystic components in the left lobe. Contrast-enhanced magnetic resonance imaging revealed an appearance consistent with an abscess with peripheral contrast enhancement, hypointensity on T1-weighted images, and hyperintensity on T2-weighted images extending downward in the second segment of the liver. Additionally, perilesional edema was observed (Figures 1-3). Percutaneous liver abscess drainage was performed under general anesthesia.

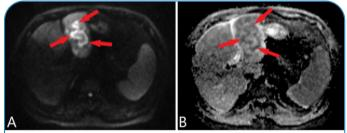

**FIGURE 2: (A, B)** Diffusion-weighted images and apparent diffusion coefficient (ADC) map reveals restricted diffusion within the lesion (arrows).

*Entamoeba histolytica* antibody seropositivity was detected. The diagnosis of amoebic liver abscess (ALA) was confirmed. The patient was treated with metronidazole (500 mg) thrice daily for

Corresponding author: Dr. Serdar Aslan. e-mail: serdaraslan28@hotmail.com

Authors' contribution: SA: Conception and design of the study, Acquisition of data; Conception and design of the study, Analysis and interpretation of data, Final approval of the version to be submitted; TB: Conception and design of the study, Acquisition of data, Drafting the article, Final approval of the version to be submitted; ROÖ: Conception and design of the study, Analysis and interpretation of data.

Conflict of interest: The author declare that they have no conflict of interest.

Financial Support: No funding was received for this study.

Received 23 November 2022 | Accepted 7 December 2022



1

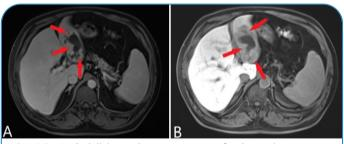

**FIGURE 3:** (A) Gadolinium enhancement except for the cystic components (arrows); (B) In the hepatobiliary phase, gadoxetic acid material is retained less than in the liver parenchyma (arrows).

14 days. *E. histolytica* is a pseudopod-forming protozoan parasite that causes proteolysis and tissue lysis. Humans are the natural hosts. Amoebic infection occurs by the ingestion of mature cysts via feces-contaminated food, water, or hands. The most common extraintestinal manifestation is ALA. Liver abscess develops in < 4% of patients<sup>1-3</sup>. ALA should be considered in patients with fever

of unknown origin, especially in those with upper right quadrant sensitivity, elevated CRP and ESR, and eosinophilia.

## ACKNOWLEDGMENTS

We offer our deepest thanks to the institutions that provided technical support for the development and implementation of this study.

## REFERENCES

- 1. Zulfiqar H, Mathew G, Horrall S. Amebiasis; In StatPearls. Treasure Island (FL): StatPearls Publishing; 2022 Jul 10.
- Saidin S, Othman N, Noordin R. Update on laboratory diagnosis of amoebiasis. Eur J Clin Microbiol Infect Dis. 2019;38(1):15-38.
- Kumanan T, Sujanitha V, Balakumar S, Sreeharan N. Amoebic Liver Abscess and Indigenous Alcoholic Beverages in the Tropics. J Trop Med. 2018;2018:6901751.

