

Images in Infectious Diseases

Intracranial lesion increase under anti-tuberculous therapy

Handan Alay^[1] and Ayşe Albayrak^[1]

[1]. Ataturk University, Faculty of Medicine, Department of Infectious Diseases and Clinical Microbiology, Erzurum, Turkey.

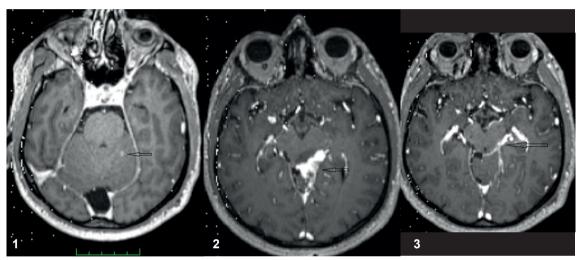

FIGURE 1: A millimetric contrast-enhancing tuberculoma focus in the left cerebellar hemisphere. **FIGURE 2:** Increased linear enhancement suggesting basilar meningitis in the basilar cisterns. **FIGURE 3:** Decreased contrast enhancement in the basal cisterns.

A 43-year-old man presented to our clinic due to headache persisting for the previous 15 days, and with fever, vomiting, and altered consciousness for two days. At physical examination, the patient was somnolent, and signs of meningeal irritation were positive. Cerebrospinal fluid (CSF) analysis revealed microprotein: 138 mg/dL, chloride: 120 mmol/L, and glucose: 32 mg/dL (simultaneous blood sugar: 128 mg/dL). The headache persisted on the seventh day of anti-microbial therapy. Magnetic resonance imaging (MRI) revealed a millimeter-scale cerebellar lesion (**Figure 1**). PCR for *Mycobacterium tuberculosis* and Quantiferon tests of CSF were positive. The patient was commenced on isoniazid, 300 mg/day, rifampicin 600 mg/day, ethambutol 2 g/ day and pyrazinamide 2 g/day. CSF culture testing over the first month of treatment was reported as *M. tuberculosis*, susceptible to anti-tuberculous drugs. In the second month of treatment, the

Corresponding Author: Dr. Handan Alay. e-mail: alayhandan@gmail.com 0000-0002-4406-014X Received 9 March 2020 Accepted 29 April 2020 patient was reexamined, complaining of severe headache. MRI of the brain revealed an increased number of lesions and basilar occlusion (**Figure 2**). Moxifloxacin and anti-edematous therapy were added to four-drug anti-tuberculous therapy. The symptoms resolved in the third month of five-drug anti-tuberculous therapy, and treatment was maintained with two-drug anti-tuberculous therapy. Improvement was recorded by MRI in the fifth month of treatment (**Figure 3**).

Central nervous system tuberculosis is a rare form of tuberculosis in immunocompetent individuals¹. It can lead to excessive tuberculosis protein release in association with basilar obliteration, particularly in tuberculous meningitis, in patients receiving anti-tuberculous therapy. This protein can lead to tuberculoma expansion, or to identification of previously unseen tuberculomas^{2,3}.

AUTHORS' CONTRIBUTIONS

HA: Conception and design of the study, analysis and interpretation of data, acquisition of data, writing, supervision, final approval of the version to be sumitted. **AA:** Conception and design of the study, analysis and interpretation of data, supervision.

CONFLICT OF INTEREST

The authors declare that there are no conflicts of interest.

REFERENCES

- 1. Centers for Disease Control and Prevention. Reported tuberculosis in the United States, 2013. US Department of Health and Human Services, Atlanta, GA 2014.
- Bernaerts A, Vanhoenacker FM, Parizel PM, Van Goethem JWM, Van Altena R, Laridon A, et al. Tuberculosis of the central nervous system: overview of neuroradiological findings. Eur Radiol. 2003;13(8):1876– 90.
- Tekin R, Kaçar E, Çevik FC, Çinar K, Çevik R. Intracranial and intramedullary tuberculoma with intravertebral abscess manifestation under anti-tuberculous treatment: A case report. Clin Neurol Neurosurg. 2013;115(9):1858-60.

Œ