Revista da Sociedade Brasileira de Medicina Tropical

Journal of the Brazilian Society of Tropical Medicine

Vol.:57 | (e00916-2024) | 2024

doi https://doi.org/10.1590/0037-8682-0101-2024

Images in Infectious Diseases

Miliary Tuberculosis with Extrapulmonary Tissue Involvement

Kemal Buğra Memiş[1] , Bircan Beyza Korkmaz[1] and Sonay Aydın[1]

[1]. Erzincan University, School of Medicine, Department of Radiology, Erzincan, Turkey.

A 37-year-old male patient visited the emergency department complaining of a cough. Thoracic computed tomography revealed the presence of widespread nodules, measuring 1-2 mm in diameter, with a miliary pattern in both lungs (Figure 1). After a diagnosis of miliary tuberculosis (TB) was confirmed through sputum culture, antituberculosis medication was initiated. During a noncontrast brain magnetic resonance imaging (MRI) scan conducted when the patient had a headache and tinnitus, several nodular lesions of different sizes were observed in the supratentorial and infratentorial white matter. These lesions, accompanied by edema, were identified as tuberculomas (Figure 2). Noncontrast lumbar MRI was performed because the patient complained of lower back pain, revealing the presence of spondylodiscitis at the L3-L5 level, which is indicative of Pott's disease and can lead to spinal canal compression (Figure 3).

TB is an infectious disease caused by Mycobacterium tuberculosis, which spreads through airborne particles. Although it primarily affects the respiratory system, it can also affect many other organs and systems of the body¹. Brain tuberculoma is a granulomatous mass resulting from the hematogenous spread of TB. It is the most severe form of extrapulmonary TB2. Spinal TB has an insidious onset and commonly affects the thoracolumbar vertebrae and can lead to deformities and neurological deficits in complicated cases³. Imaging in patients diagnosed with TB can help detect possible extrapulmonary involvement early, preventing neurological impairment and other complications by prompt initiation of therapy.

Kemal Bugra Memis, MD e-mail: kemalbugramemis@gmail.com

Authors' contribution: KBM: Conception and design of the study, Acquisition of data, Supervision, Materials, Data collection, Writing, Final approval of the version to be submitted, Critical review contribution type; BBK: Conception and design of the study, Materials, Final approval of the version to be submitted, Literature review, Writing; SA: Conception and design of the study, Analysis and interpretation of data, Drafting the article, Final approval of the version to be submitted, Writing, Critical review contribution type.

Conflict of Interest: The authors declare no conflict of interest.

Financial Support: This research received no external funding.

Received 20 March 2024 - Accepted 19 April 2024

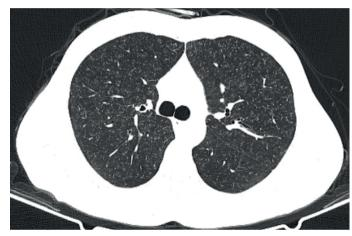

FIGURE 1: Axial noncontrast thoracic computed tomography image showing multiple micronodules randomly distributed in the bilateral lungs (miliary nodular pattern).

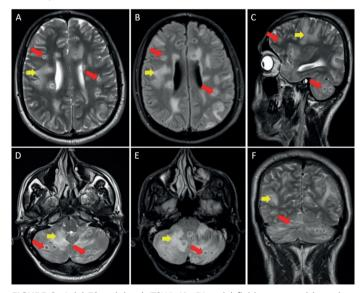

FIGURE 2: Axial T2-weighted (T2W) (A, D), axial fluid attenuated inversion recovery (FLAIR) (B, E), sagittal (C), and coronal (F) T2W brain magnetic resonance (MR) images showing lesion foci with a centrally hypointense and peripheral hyperintense signal intensity (red arrows), which are numerous at the supra and infratentorial levels, most of which are subcortical, accompanied by peripheral vasogenic edema (yellow arrows) in some regions.







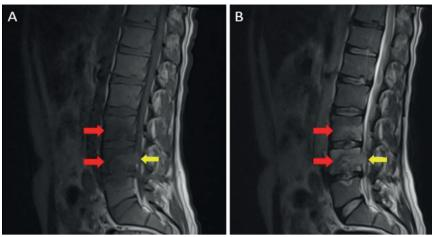

FIGURE 3: Noncontrast sagittal T1-wighted (T1W) **(A)** and T2-weighted (T2W) **(B)** lumbar magnetic resonance (MR) images show cortical irregularities accompanied by peripheral medullary bone marrow edema **(red arrows)** in the end plates adjacent to the L3-L4 and L4-L5 intervertebral discs. In addition, there are heterogeneous T2 signal increases in defined intervertebral discs. An abscess collection narrowing the spinal canal is also observed adjacent to the posterior corpus of the L4 vertebra **(yellow arrows)**.

ACKNOWLEDGEMENTS

The authors thank the research staff at the Radiology Department of Erzincan University for their valuable assistance.

REFERENCES

- 1. Burrill J, Williams CJ, Bain G, Conder G, Hine AL, Misra RR. Tuberculosis: a radiologic review. Radiographics. 2007;27(5):1255-73.
- 2. Shankar GS, Nair S, Jacob T, Idikula MJ. Brain tuberculoma: a 52-year-old woman case report. Access Microbiol. 2023;5(10):000634.v4.
- Kubihal V, Sharma R, Krishna Kumar RG, Chandrashekhara SH, Garg R. Imaging update in spinal tuberculosis. J Clin Orthop Trauma. 2021;25:101742.