

**Table 1** Summary of the reported cases of pediatric trichilemmal cyst

Authors	Age/sex	Site	Size	Clinical features	Color
Imamura H, et al. <sup>2</sup>	10/male	Flexor aspect of thigh	About 15 × 20 mm	Elastic, soft, non-tender nodule	Slightly blue
Madan S, Joshi R. <sup>3</sup>	5/male	Ventral aspect of the frenulum of the penis	15 × 16 mm	Soft, cystic, smooth-surfaced, elastic, non-tender, and relatively mobile mass	Unidentified
Our case	9/male	Above eyebrow	7 × 5 mm	Slightly dome-shaped, non-tender subcutaneous nodule	Slightly red

## Authors' contributions

Mai Endo: Design of the study; Writing of the manuscript; data collection, analysis and interpretation; review and approval of the final version of the manuscript.

Toshiyuki Yamamoto: Design of the study; writing of the manuscript; data collection, analysis, and interpretation; review and approval of the final version of the manuscript.

- Imamura H, Izumi T, Kimura S. Two cases of trichilemmal cyst on the thigh. *Jpn J Clin Dermatol* (in Japanese). 1997;51:168–70.
- Madan S, Joshi R. Trichilemmal cyst of the penis in a paediatric patient. *Sultan Qaboos Univ Med J*. 2015;15:e129–32.

Mai Endo \*, Toshiyuki Yamamoto 

*Department of Dermatology, Fukushima Medical University, Fukushima, Japan*

\* Corresponding author.

E-mail: [enmai04@fmu.ac.jp](mailto:enmai04@fmu.ac.jp) (M. Endo).

Received 29 March 2022; accepted 1 May 2022

Available online 16 September 2023

<https://doi.org/10.1016/j.abd.2022.05.012>

0365-0596/ © 2023 Sociedade Brasileira de Dermatologia.

Published by Elsevier España, S.L.U. This is an open access article under the CC BY license (<http://creativecommons.org/licenses/by/4.0/>).

## Conflicts of interest

None declared.

## References

- Jha AK, Sinha R, Prasad S, Kumar S. Multiple trichilemmal cysts of the scalp in a young male. *Int J Trichol*. 2015;7:167–9.

## Pigmented squamous cell carcinoma in a non-photo-exposed area of an indigenous woman<sup>☆</sup>



Dear Editor,

A 67-year-old indigenous woman, living in a reservation in the north of the state of Espírito Santo, Brazil, previously hypertensive and a smoker, reported an erythematous area on her left thigh of more than ten years duration, with radial growth and mild pruritus. On examination, she had an infiltrated erythematous, brownish, hyperkeratotic plaque on the proximal portion of the left thigh, a non photo-exposed area (Fig. 1). There was no evidence of solar elastosis around the lesion. Inguinal lymph node enlargement was not identified. Dermoscopy showed deposits of a black pigment,

erythema, and central linear vessels, in addition to glomerular vessels and peripheral striae.

The main diagnostic hypotheses were Bowen's disease, melanoma and verrucous syndrome (PLECT - paracoccidiodomycosis, leishmaniasis, sporotrichosis, chromomycosis, cutaneous tuberculosis).

Cultures were performed for fungi and bacteria, which were negative. Histopathological evaluation of an incisional biopsy showed compact hyperkeratosis, acanthosis, impaired cell maturation, pigment deposits, without an increase in melanocytes, in addition to atypical keratinocytes and mitoses in the middle portion of the epidermis, confirming pigmented Bowen's disease (Fig. 2).

Initially, imiquimod 50 mg/g cream was prescribed to reduce the lesion and facilitate excision, but without a satisfactory response. The lesion was excised with a Limberg flap, and the anatomopathological analysis showed invasion of the deep reticular dermis, characterizing pigmented squamous cell carcinoma (SCC - Fig. 3). Immunohistochemistry showed positivity of keratinocytes for EMA (epithelial membrane antigen) and p53 and p63 proteins, confirming the diagnosis (Fig. 4).

Squamous cell carcinoma (SCC) accounts for 20% to 50% of skin cancers in Brazil. It is more common in Caucasians

<sup>☆</sup> Study conducted at the Department of Dermatology, Hospital Universitário Cassiano Antônio Moraes, Universidade Federal do Espírito Santo, Vitória, ES, Brazil.



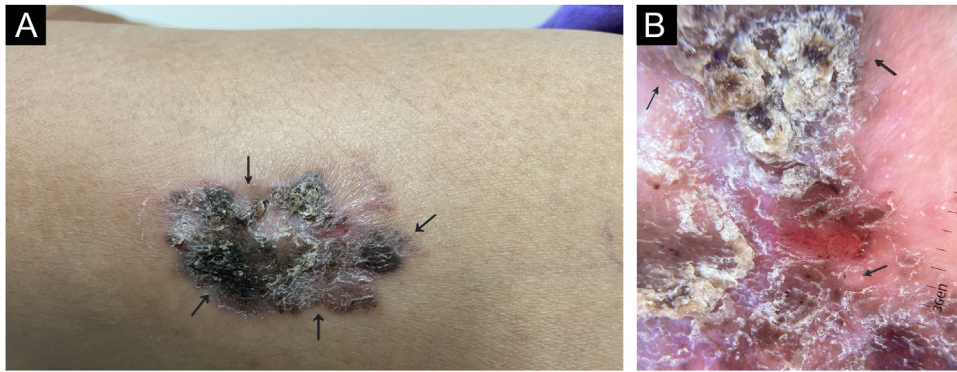

**Figure 1** (A) On examination, an infiltrated erythematous-brownish plaque was observed, surmounted by a hyperkeratotic area, in the proximal lateral region of the left thigh (covered area). (B) Dermoscopy showing erythema and linear vessels in the central region, areas of black pigment and glomerular vessels and radiated pigment in the periphery.



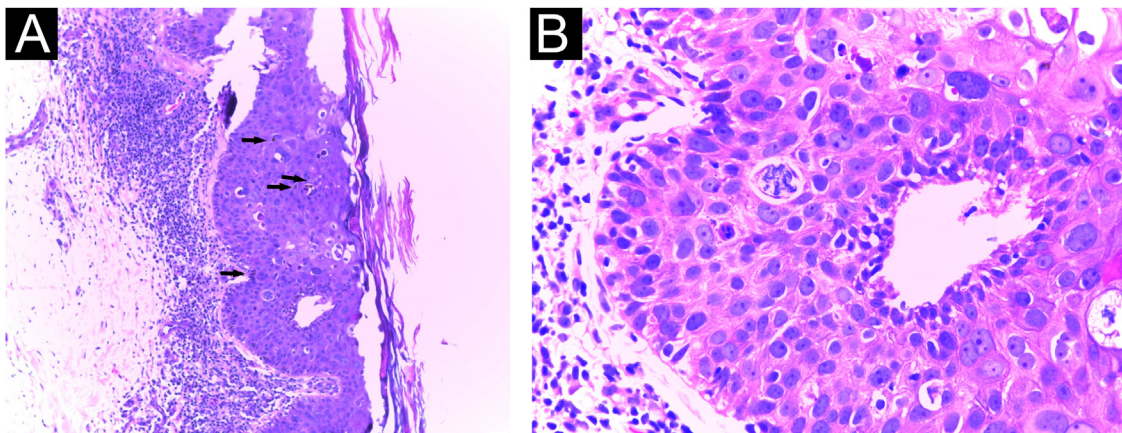

**Figure 2** Histopathology of an incisional biopsy, which suggested the diagnosis of pigmented SCC *in situ*. (A) Compact hyperkeratosis, acanthosis and pigment deposits, in addition to atypical keratinocytes and mitoses in the middle portion of the epidermis (Hematoxylin & eosin,  $\times 40$ ). (B) At higher magnification, atypical keratinocytes and mitoses (Hematoxylin & eosin,  $\times 400$ ).



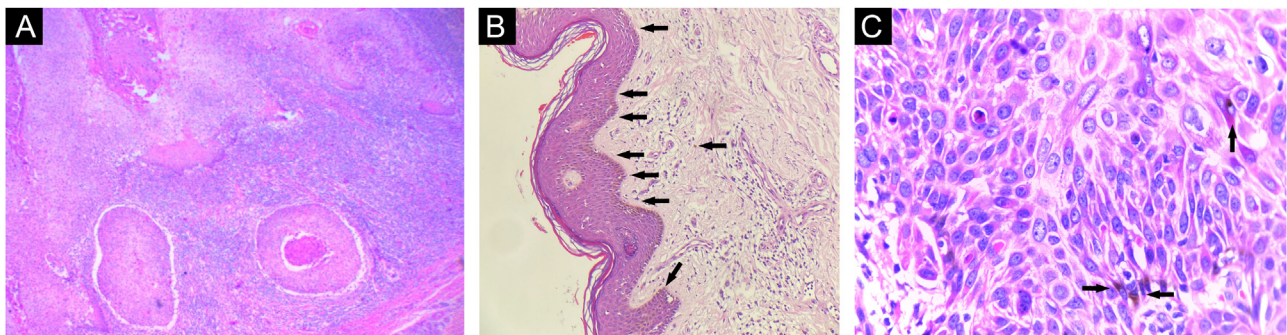

**Figure 3** Histopathology of the excisional biopsy. (A) Invasive cutaneous neoplasm consisting of atypical and pleomorphic cells with clear eosinophilic cytoplasm and pleomorphic nuclei with abundant keratinization (Hematoxylin & eosin,  $\times 100$ ). (B) Pigment deposits (Hematoxylin & eosin,  $\times 40$ ). (C) At higher magnification, keratinocyte atypia and pigment deposits (Hematoxylin & eosin,  $\times 400$ ).

and in those over 60 years of age, with exposure to ultraviolet radiation being the main risk factor.<sup>1</sup> One of its variants is the pigmented SCC, a rare and poorly described subtype.<sup>2</sup>

Pigmented SCCs represent between 0.01% to 7% of all SCCs according to the literature in English, although

other authors have identified a prevalence of almost 25% (due to the inclusion of tumors with only small areas of pigmentation).<sup>2,3</sup>

The first Brazilian case of this subtype was published in 2009, describing a blackish exophytic nodular lesion in the right malar region, with a one-year evolution, in an elderly





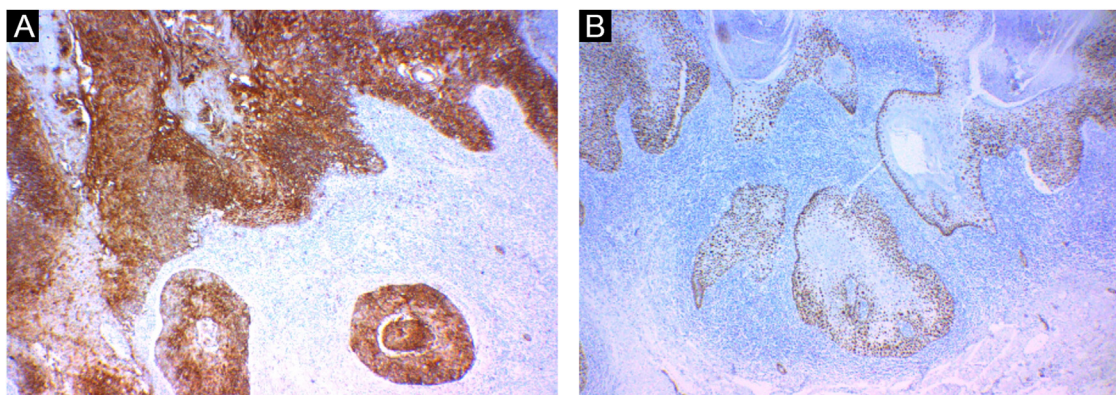

**Figure 4** Immunohistochemistry. (A) Positivity for EMA (epithelial membrane antigen). (B) Positivity for p63 protein.

Caucasian woman.<sup>4</sup> This is considered the typical manifestation of pigmented SCC: rapidly evolving pigmented papule or plaque in a photoexposed area (especially head and neck), in elderly patients.<sup>5</sup> The literature shows only one case of a lesion in a non-photo exposed area, such as the present report, which was a brownish nodule with ulceration in the right lumbar region.<sup>5</sup>

There is no specific dermoscopic description for pigmented SCC. The few publications used terms that are characteristic of melanocytic lesions, such as striae, globules, and homogeneous blue pigmentation, or of keratinized tumors, such as atypical vessels and whitish halo associated with the keratinization process.<sup>3,6</sup>

The differential diagnosis is challenging and includes melanoacanthoma, melanoma, and squamomelanocytic tumor, as well as pigmented variants of basal cell carcinoma, Bowen's disease, actinic keratosis, and pilomatricoma.<sup>5</sup> Therefore, histopathology is essential for diagnostic confirmation, which may reveal proliferation of atypical keratinocytes and frequent mitoses. The pigment can be seen both in the cytoplasm of keratinocytes and in dispersed, non-neoplastic melanocytes and melanophages in the surrounding stroma.<sup>2</sup>

Immunohistochemistry can help in the diagnosis. Epithelioid cells express EMA (epithelial membrane antigen), p40 and p53 proteins, and high and/or low molecular weight cytokeratins. Melanocytes may exhibit positive immunoreactions for S-100, tyrosinase, and HMB-45.<sup>2,4,7</sup> HMB-45 is a mouse monoclonal antibody against Pmel17/gp100, thought to be specific for activated or neoplastic melanocytes, such as melanoma cells. In HMB-45-positive cases of pigmented SCC, the expression of this marker is thought to be secondary to melanocyte stimulation in response to antigens released by the tumor.<sup>5</sup>

Several terms are used in an attempt to characterize tumors consisting of two or more types of neoplastic cells. Pigmented SCC seems to be part of those described as colonized. In these, a group of tumor cells is deposited around and colonizes another pre-existing neoplasm. This behavior can be observed in benign or malignant epithelial neoplasms that are secondarily populated by melanocytes without atypia, such as pigmented actinic keratosis, melanoacanthoma, and pigmented basal cell carcinoma. The dynamics

involved in the melanocytic colonization of these tumors have yet to be elucidated.<sup>5,7</sup>

The biological behavior of this neoplasm is unclear due to the limited number of publications, but its course is believed to be similar to that of conventional SCC.<sup>5</sup> The present report emphasizes the importance of including pigmented SCC as a differential diagnosis of pigmented lesions, even in atypical locations and in non-Caucasian patients.

### Financial support

None declared.

### Authors' contributions

Luana Amaral de Moura: Design and planning of the study; drafting and editing of the manuscript; collection, analysis, and interpretation of data; critical review of the literature; critical review of the manuscript.

Lucia Martins Diniz: Design and planning of the study; effective participation in research orientation; intellectual participation in the propaedeutic and/or therapeutic conduct of the studied case; critical review of the literature; critical review of the manuscript; approval of the final version of the manuscript.

Emilly Neves Souza: Design and planning of the study; drafting and editing of the manuscript; collection, analysis, and interpretation of data; critical review of the literature.

Lucas Amaral de Moura: Design and planning of the study; drafting and editing of the manuscript; collection, analysis, and interpretation of data; critical review of the literature.



### Conflicts of interest

None declared.

### References

1. gbm.org [Internet]. Cartilha de tratamento - CEC de pele. 2019. Grupo Brasileiro de Melanoma. [Cited 2022 Mar 4]. Available from: <https://gbm.org.br/wp-content/uploads/2019/09/livreto-GBM-v2.pdf>.

2. Satter EK. Pigmented squamous cell carcinoma. *Am J Dermatopathol*. 2007;29:486–9.
3. Corneli P, Moscarella E, Di Brizzi EV, Ronchi A, Zalaudek I, Alfano R, et al. Pigmented squamous cell carcinoma: is the reported prevalence real? *Dermatol Pract Concept*. 2019;9:150–1.
4. Jeunon T, Vita-Campos CM, Azeredo-Coutinho RB. Case for diagnosis: pigmented squamous cell carcinoma. *An Bras Dermatol*. 2009;84:293–5.
5. Dimitra K, Vassiliki Z, Maria G, Chrisoula S. Pigmented squamous cell carcinoma of the lower back skin: a case report and review of the literature. *Pigmentary Disorders*. 2015;2:165.
6. Giorgi V, Alfaioli B, Papi F, Janowska A, Grazzini M, Lotti T, et al. Dermoscopy in pigmented squamous cell carcinoma. *J Cutan Med Surg*. 2009;13:326–9.
7. Morais PM, Schettini APM, Rocha JA, Silva Júnior RCD. Pigmented squamous cell carcinoma: case report and importance of differential diagnosis. *An Bras Dermatol*. 2018;93:96–8.

Luana Amaral de Moura <sup>a,\*</sup>, Lucia Martins Diniz <sup>a</sup>,  
Emilly Neves Souza <sup>a</sup>, Lucas Amaral de Moura <sup>b</sup>

<sup>a</sup> *Department of Dermatology, Hospital Universitário Cassiano Antônio Moraes, Universidade Federal do Espírito Santo, Vitória, ES, Brazil*

<sup>b</sup> *Faculdade Multivix, Cachoeiro de Itapemirim, Itapemirim, ES, Brazil*

\* Corresponding author.

E-mail: [luanamoura@gmail.com](mailto:luanamoura@gmail.com) (L.A. Moura).

Received 26 March 2022; accepted 23 June 2022

Available online 23 September 2023

<https://doi.org/10.1016/j.abd.2022.06.008>

0365-0596/ © 2023 Sociedade Brasileira de Dermatologia.

Published by Elsevier España, S.L.U. This is an open access article under the CC BY license (<http://creativecommons.org/licenses/by/4.0/>).