

October 2008 issue, vol. 91 (4), pages e38-e40

In the case report “Right Ventricular Arrhythmogenic Dysplasia”, pages e38-e-40, consider as correct the following legend of figure 1, replacing the one published on page e39 and on the cover of the *Brazilian Archives of Cardiology*:



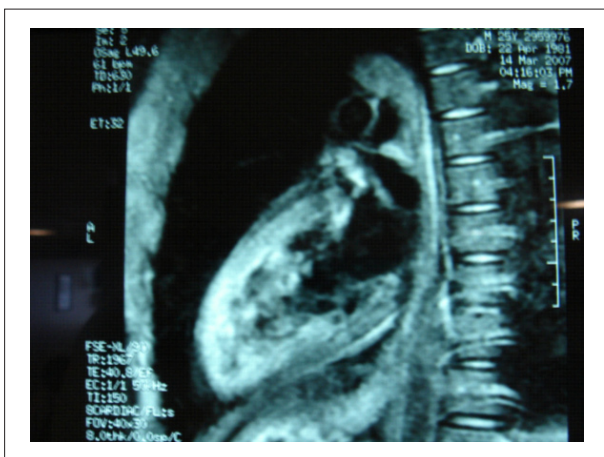

Figure 1 - Heart Magnetic Resonance Imaging (MRI), disclosing the right ventricular dysplasia.