

This study thoroughly analyzed the IPs of hospitalization-based CADR and associated factors. However, the main limitation of this study is how to precisely determine the culprit drugs and IPs. Although IP and the culprit drug of each CADR patient were recorded in the electronic medical system, the nature of the retrospective design implied that the criteria were not unified. Consequently, the results may be biased.

In conclusion, this descriptive analysis suggested that severe and mild-to-moderate types of CADR might be different diseases, especially in culprit drugs and IPs. Longer IPs were significantly associated with severe types, oral administration and allopurinol/anticonvulsants. This result may be helpful in understanding the IPs of CADR and assessing the severity of CADR.

### Financial support

This study was supported by the Postdoctoral Research Foundation of Chongqing Medical University (n° 2-01-02-04-P0474) and the Special Foundation for Postdoctoral Research Projects of Chongqing, Grant Number: 2021XM3080.

### Authors' contributions

Xiaoli Chen: Methodology; data curation; visualization.  
Li Hu: Conceptualization; project administration.  
Zupeng Xiao: Resources; writing - review & editing.  
Hanyi Wu: Validation; data curation.  
Aijun Chen: Investigation; supervision.  
Rentao Yu: Formal analysis; funding acquisition; software; roles/writing - original draft.

### Conflicts of interest

None declared.

### Acknowledgment

The patients in this manuscript have given written informed consent to the publication of their case details.

### References

1. Hoetzenecker W, Nägele M, Mehra ET, Jensen AN, Saulite I, Schmid-Grendelmeier P, et al. Adverse cutaneous drug eruptions: current understanding. *Semin Immunopathol.* 2016;38:75–86.
2. Chan FL, Shear NH, Shah N, Olteanu C, Hashimoto R, Dodiuk-Gad RP. New discoveries and updates on cutaneous adverse drug reactions presented at the 24<sup>th</sup> world congress of dermatology, Milan, Italy, 2019. *Drug Saf.* 2020;43:179–87.
3. Quach HT, Johnson DB, LeBoeuf NR, Zwerner JP, Dewan AK. Cutaneous adverse events caused by immune checkpoint inhibitors. *J Am Acad Dermatol.* 2021;85:956–66.
4. Zhang J, Lei Z, Xu C, Zhao J, Kang X. Current perspectives on severe drug eruption. *Clin Rev Allergy Immunol.* 2021;61:282–98.
5. Duong TA, Valeyrie-Allanore L, Wolkenstein P, Chosidow O. Severe cutaneous adverse reactions to drugs. *Lancet.* 2017;390:1996–2011.

Xiaoli Chen , Li Hu , Zupeng Xiao , Hanyi Wu ,  
Aijun Chen \*, Rentao Yu \*

Department of Dermatology, The First Affiliated Hospital of Chongqing Medical University, Chongqing, China

Corresponding author.

E-mail: [cajhx@aliyun.com](mailto:cajhx@aliyun.com) (A. Chen),  
[fishcoolyu@outlook.com](mailto:fishcoolyu@outlook.com) (R. Yu).

Received 4 April 2022; accepted 31 May 2022;  
Available online 25 January 2023

<https://doi.org/10.1016/j.abd.2022.05.003>

0365-0596/ © 2022 Sociedade Brasileira de Dermatologia.

Published by Elsevier España, S.L.U. This is an open access article under the CC BY license (<http://creativecommons.org/licenses/by/4.0/>).

## Efficacy of oral *Polypodium leucotomos*, colchicine cream and ingenol mebutate in the treatment of actinic keratoses and cutaneous field cancerization: a randomized clinical trial<sup>☆</sup>



Dear Editor,

Cutaneous field cancerization (CFC) comprises an area of clinically normal skin with genetically altered cells, justifying the high incidence of neoplasms, or the recurrence of completely excised tumors.<sup>1</sup> Actinic keratosis (AK) is a man-

ifestation of CFC the treatment of which may contribute to the reduction of skin tumors.<sup>2</sup>

*Polypodium leucotomos* (PL) contains polyphenols with possible antineoplastic activity. Treatment with photodynamic therapy (PDT) plus oral PL for six months reduced facial AK lesions by 88%, which was slightly higher than treatment with PDT alone (71%).<sup>3</sup> Topical colchicine promoted a reduction in AK lesions similar to a session of PDT on the forearms.<sup>4</sup> Ingenol mebutate (IM) provides 42% total clearance of AKs on the forearms, with a sustained effect after six months.<sup>5</sup>

To date, there are no studies comparing colchicine with IM in the treatment of CFC or evaluating the efficacy of oral PL.

A randomized, self-controlled, factorial, double-blind trial was carried out for oral treatment and an open-label trial for topical treatments, aiming to evaluate the effec-

<sup>☆</sup> Study conducted at the Dermatology Outpatient Clinic, Faculty of Medicine, Universidade Estadual Paulista, Botucatu, SP, Brazil.

tiveness of 0.5% colchicine cream, 0.05% IM gel and oral PL in the treatment of AKs and CFC on the forearms.

The study was carried out at the Dermatology outpatient clinic of the UNESP Faculty of Medicine between May/2019 and December/2020. Fifty immunocompetent individuals with three to ten AKs on both forearms, with no other skin condition, were randomized to receive PL 500 mg orally 2×/day or a placebo tablet containing hydrocellulose at the same dose and in capsules of identical color and size (PLAC) for 60 days. After randomization of the oral treatment, their forearms were randomized to receive: Colchicine 0.5% cream 2×/day for 7 days (COL), IM 0.05% gel (Picato®, LEOPharma®) 1×/day for two days (IM), or just SPF30 sunscreen (Anthelios XL Protect®; SC). All patients were instructed to use sunscreen on their forearms. Thus, six groups of forearms undergoing treatment were formed: PL + COL, PL + IM, PL + SC, PLAC + COL, PLAC + IM and PLAC + SC.

The participants were assessed on D0 for inclusion, randomization, clinical assessment: AK count, actinic keratosis severity score (AKSS),<sup>6</sup> Forearm photoaging scale (FPS)<sup>7</sup> and the starting of treatment; on D15 for assessment of adverse events (AE); on D60 and D180 for further clinical evaluation.

Twelve patients were selected by convenience and biopsied on D0, D60, and D180, in the central region of each forearm, in an area free of lesions that were clinically compatible with AK, for evaluation of the KIN (keratinocyte intraepithelial neoplasia) score.<sup>8</sup>

The study was approved by the Ethics Committee, and the clinical trial was registered at REBEC (<https://ensaiosclinicos.gov.br/rg/RBR-5q5dg8>).

The primary endpoint was total AK clearance on D60. The secondary endpoints were: partial clearance (–50% AK) and reduction in CFC activity, analyzed by AKSS, FPS, and KIN, on D60 and D180, aiming at analyzing the maintenance of treatment response over time. The sample was sized to detect >20% reduction difference between the groups (power=0.9; alpha=0.05), resulting in 16 forearms per group (48 patients).

All participants included in the study were part of the ITT (Intention To Treat) population. The AK, AKSS, FPS and KIN evaluations were compared according to the time and groups using a generalized linear model of mixed effects. Missing values/dropouts were assigned by the mixed model analysis. The significance was set at a one-tailed  $p < 0.05$ .

There were 77 eligible patients for the study, but 27 were excluded (15 did not meet all the inclusion criteria on both forearms and 12 refused to participate). Fifty patients were then included so 25 were randomized to the PL group and 25 to the PLAC group. The groups were thus formed: PL + COL (17 forearms), PL + IM (16), PL + SC (17), PLAC + COL (17), PLAC + IM (15), and PLAC + SC (18). There were four dropouts, two on D60 and two on D180 (one for each oral treatment group), not associated with adverse effects of the treatments.

The main demographic characteristics of the participants are shown in Table 1. Total clearance on D60 was observed in two forearms (8.0%) in the PL group and three (12.0%) in the PLAC group, with no difference between them ( $p = 0.26$ ). Regarding topical treatments, total clearance was obtained in five forearms (14.7%) in the COL group, five (16.1%) in the IM, and one (2.8%) in the SC group ( $p = 0.8$ ). Partial

**Table 3** Results of KIN for the groups COL, SC and IM (n = 24 forearms).

Variable	COL (n = 6)	SC (n = 8)	IM (n = 10)
D0			
KIN 0	0 (-)	0 (-)	0 (-)
1	1 (17%)	2 (25%)	2 (20%)
2	0 (-)	3 (37%)	7 (70%)
3	5 (83%)	3 (38%)	1 (10%)
D60			
KIN 0	1 (17%)	0 (-)	3 (30%)
1	0 (-)	2 (25%)	3 (30%)
2	4 (67%)	5 (62%)	3 (30%)
3	1 (17%) <sup>a</sup>	1 (13%)	1 (10%)
D180			
KIN 0	3 (50%)	0 (-)	2 (20%)
1	0 (-)	3 (37%)	3 (30%)
2	3 (50%)	3 (38%)	3 (30%)
3	0 (-) <sup>b</sup>	2 (25%)	2 (20%)

SC, SPF30 sunscreen; IM, ingenol mebutate; COL, colchicine.

<sup>a</sup>  $p(T0 \text{ vs. } T60) < 0.05$ ; <sup>b</sup>  $p(T0 \text{ vs. } T180) < 0.05$ .

clearance was achieved in 11 (44.0%) forearms in the PL group, 11 (44.0%) in the PLAC ( $p = 0.26$ ); 18 (52.9%) in the COL, 17 (54.8%) in the IM and nine (25.7%) in the SC group ( $p = 0.24$ ).

The results after 60 and 180 days for AK lesions, forearm photoaging scale, and AKSS are shown in Table 2 and Fig. 1.

The KIN analysis showed no interference of oral treatments on its behavior on D60 and D180, so the assessment was subsequently performed with topical treatments only. On the other hand, further analysis of the effect of topical treatments showed that COL reduced KIN after 60 and 180 days of treatment ( $p < 0.05$ ), while the other treatments did not show a similar response (Table 3).

As for the adverse events (AEs), two patients (8%) in the PLAC group had diarrhea and two in the PL group (8%) had epigastric pain. Regarding topical treatments, local moderate AEs were seen in 13% of the IM group, 23%, and 8% of the COL and SC groups.

The only trial with oral PL in CFC associated it with two sessions of PDT, with a greater reduction in scalp AK lesions when compared to PDT alone.<sup>3</sup> Although the present study was performed on forearms, whose results are less significant, the previous study was not placebo-controlled, suggesting a possible bias.

Topical 0.5% colchicine cream twice a week for 10 days was compared with a session of PDT on forearms for treatment of AK, showing a total clearance of 17% and a reduction of 42% in AK lesions, with no differences in PDT.<sup>4</sup> In the present study, total clearance was comparable (16%). Another observation is its superiority over SC even on D180 regarding AK lesions and FPS, suggesting a sustained response. Recently, tirbanibulin, a synthetic inhibitor of tubulin polymerization similar to colchicine, showed promising results in the treatment of AKs of the face, with total clearance in 54% of the patients evaluated two months after its topical use at 1% for five days in the treatment of CFC, which reinforces the positive evidence regarding the use of antiproliferative drugs.

**Table 1** Main demographic characteristics of the participants (n = 50).

Variables	PL (n = 25)	PLAC (n = 25)	Total
Age (years), mean (SD)	75 (7)	70 (8)	72 (8)
Sex, n (%)			
Male	17 (68)	15 (60)	32 (64)
Female	8 (32)	10 (40)	18 (36)
Phototype, n (%)			
I	3 (12)	4 (16)	7 (14)
II	18 (72)	14 (56)	32 (64)
III	4 (16)	7 (28)	11 (22)
Chronic exposure to sunlight, n (%)	24 (96)	24 (96)	48 (96)
Smoking, n (%)	7 (28)	9 (36)	16 (32)
Level of schooling, n (%)			
Elementary School	20 (80)	23 (92)	43 (86)
High school	4 (16)	2 (8)	6 (12)
Higher Education	1 (4)	- (-)	1 (2)
AK lesions, median (p25-p75) <sup>a</sup>	12 (11–15)	11 (9–12)	11 (10–13)
FPS, median (p25-p75) <sup>a</sup>	208 (184–212)	184 (144–208)	194 (164–212)
AKSS, median (p25-p75) <sup>a</sup>	20 (15–25)	17 (13–25)	18 (14–25)

PL, *P. leucotomos* group; PLAC, Placebo group; FPS, Forearm Photoaging Scale; AKSS, Actinic keratosis severity score.

<sup>a</sup> Sum of the two treated forearms.

**Table 2** Main clinical outcomes resulting from treatments (n = 100 forearms).

Variable	PL + COL (n = 17)	PL + IM (n = 16)	PL + SC (n = 17)	PLAC + COL (n = 17)	PLAC + IM (n = 15)	PLAC + SC (n = 18)
AK						
DO	6.0 (1.7)	6.2 (1.5)	6.1 (1.6)	4.8 (1.5)	5.5 (1.2)	5.7 (1.4)
D60	<b>3.6 (3.0)<sup>a,c</sup></b>	3.7 (2.2) <sup>a</sup>	<b>4.5 (2.1)<sup>a,c</sup></b>	<b>2.6 (1.9)<sup>a,c</sup></b>	4.5 (0.7) <sup>a</sup>	<b>4.1 (2.5)<sup>c</sup></b>
D180	<b>2.6 (1.9)<sup>b,c</sup></b>	3.0 (2.2) <sup>b</sup>	<b>4.4 (2.7)<sup>b,c</sup></b>	<b>2.1 (1.8)<sup>b,c</sup></b>	1.5 (2.2) <sup>b</sup>	<b>2 (1.5)<sup>b,c</sup></b>
FPS						
DO	94.8 (15.6)	95.8 (17.2)	94.3 (16.6)	88.8 (17.0)	88.5 (26.1)	91.1 (20.6)
D60	83.0 (15.0) <sup>a</sup>	82.9 (15.9) <sup>a</sup>	85.7(19.1) <sup>a</sup>	78.1 (23.0) <sup>a</sup>	74.5 (14.8) <sup>a</sup>	82.8 (20.1)
D180	<b>86.6 (13.9)<sup>b,c</sup></b>	82.8 (16.7) <sup>b</sup>	<b>85.0(18.9)<sup>b,c</sup></b>	<b>68.9 (18.0)<sup>b,c</sup></b>	72.5 (26.1) <sup>b</sup>	<b>84.6 (12.8)<sup>c</sup></b>
AKSS						
DO	10.2 (5.9)	10.6 (4.8)	9.7 (3.5)	8.2 (5.0)	10.5 (0.7)	8.6 (3.1)
D60	4.8 (4.1) <sup>a</sup>	5.5 (4.3) <sup>a</sup>	6.5 (3.7) <sup>a</sup>	3.4 (2.6) <sup>a</sup>	6.5 (3.5)	5.0 (3.4)
D180	<b>4.2 (4.4)<sup>b,c,d</sup></b>	<b>6.1 (4.9)<sup>b,d</sup></b>	<b>7.1 (6.3)<sup>b,c,d</sup></b>	<b>3.5 (4.2)<sup>b,c,d</sup></b>	<b>3.5 (4.95)<sup>d</sup></b>	<b>3.3(2.4)<sup>b,c,d</sup></b>

PL, *Polypodium leucotomos*; SC, sunscreen, SPF 30; IM, ingenol mebutate; COL, colchicine; AK, actinic keratosis counts; FPS, Forearm Photoaging Scale. AKSS, Actinic keratosis severity score.

<sup>a</sup> p(T0 vs. T60) < 0.05; <sup>b</sup> p(T0 vs. T180) < 0.05; <sup>c</sup> p(SC vs. COL) < 0.05; <sup>d</sup> p(PL vs. PLAC) < 0.05.

Bold entries are significant results found for treatments prescribed.

IM has already been compared with some of the available treatments, showing similar efficacy to diclofenac and imiquimod, with the benefit of a shorter treatment regimen. On the other hand, the present study showed a lower clearance than that presented in the literature. In the present study, treated areas were larger than 25 cm<sup>2</sup>, as recommended by the manufacturer, which may have reduced the effectiveness of IM due to the lower concentration of the product per unit area.

The European Medicines Agency has suspended the marketing of IM after reviewing phase IV studies that showed a possible relationship with an increased risk of squamous cell carcinoma.<sup>9</sup> One of the participants in the IM group developed, on D180, a keratoacanthoma on the forearm, emphasizing the importance of long-term follow-up. There is, therefore, the possibility of publication bias of studies

with IM in the treatment of AK, explaining the controversy between the results.

The loss of nuclear polarization contributes to the characterization of CFC activity.<sup>10</sup> The reduction of KIN by colchicine is evidence of its effects on keratinocyte proliferation. This same parameter was evaluated in a previous study, with similar results after 60 days of treatment.<sup>4</sup> This study is the first to assess the sustained response of keratinocyte dysplasia after colchicine use. More studies are needed, including different doses and routes rather than topical colchicine, aiming to assess the histopathological reduction of CFC activity.

This study has limitations: it was conducted in a single center in the Brazilian Unified Health System (SUS, *Sistema Único de Saúde*), which minimizes the generalization of the results. Additionally, both PL and colchicine were produced



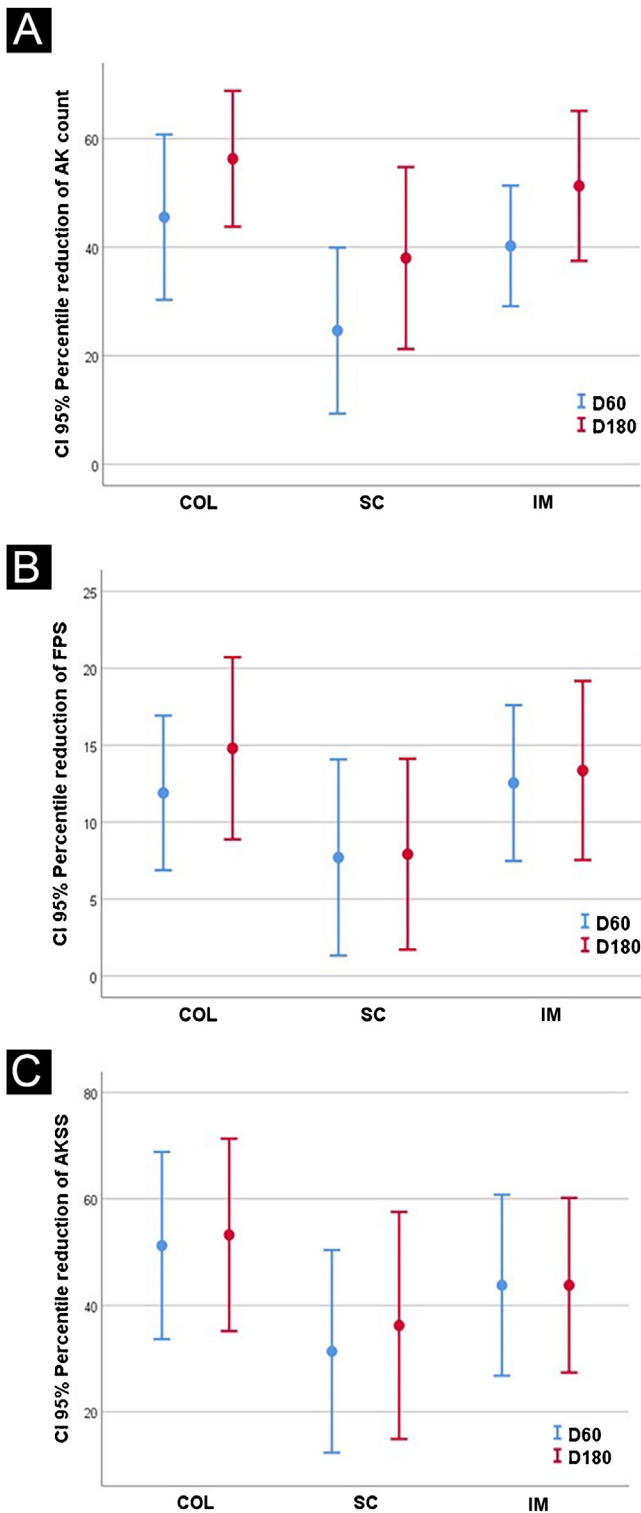

**Figure 1** Confidence intervals: (A) AK count; (B) forearm photoaging scale (FPS) and (C) actinic keratosis severity score (AKSS).

in a manipulation pharmacy, which may result in some variability in relation to the industrial product.

In conclusion, colchicine showed to be effective and tolerable in the treatment of AKs and CFC, also improving the signs of photodamage on the forearms, which may repre-

sent an alternative in the treatment of CFC, especially for the low-income population.

## Authors' contributions

Miola AC: Design and planning of the study; effective participation in research orientation; collection, analysis, and interpretation of data; critical review of the literature; critical review of the manuscript; writing and approval of the final version of the manuscript.

Miot HA: Design and planning of the study; effective participation in research orientation; project development, analysis and interpretation of data; critical review of the literature; critical review of the manuscript, writing and approval of the final version of the manuscript.

## Financial support

FUNADERM (Fundo de Apoio à Dermatologia).

## Conflicts of interest

None declared.

## References

1. Curtius K, Wright NA, Graham TA. An evolutionary perspective on field cancerization. *Nat Rev Cancer*. 2017;18:19-32.
2. Reinehr CPH, Bakos RM. Actinic keratoses: review of clinical, dermoscopic, and therapeutic aspects. *An Bras Dermatol*. 2019;94:637-57.
3. Auriemma M, Di Nicola M, Gonzalez S, Piaserico S, Capo A, Amerio P. Polypodium leucotomus supplementation in the treatment of scalp actinic keratosis: could it improve the efficacy of photodynamic therapy? *Dermatol Surg*. 2015;41:898-902.
4. Miola AC, Ferreira ER, Lima TRR, Schmitt JV, Abbade LPF, Miot HA. Effectiveness and safety of 0.5% colchicine cream vs. photodynamic therapy with methyl aminolaevulinate in the treatment of actinic keratosis and skin field cancerization of the forearms: a randomized controlled trial. *Br J Dermatol*. 2018;179:1081-7.
5. Hanke CW, Albrecht L, Skov T, Larsson T, Østerdal ML, Spelman L. Efficacy and safety of ingenol mebutate gel in field treatment of actinic keratosis on full face, balding scalp, or approximately 250 cm<sup>2</sup> on the chest: a phase 3 randomized controlled trial. *J Am Acad Dermatol*. 2020;82:642-50.
6. Arruda GO, Miola AC, Miot HA, Schmitt JV. Clinical characteristics of actinic keratoses and their histological correlations: suggestion for a clinical severity scale. *Surg Cosmet Dermatol*. 2022;14:e20220083.
7. Guimarães COZ, Bagatin E, Guadanhim LRS, Sternberg F, Picosse FR, Nunes G, et al. Development and validation of a clinical scale for the evaluation of forearm skinphotoaging. *J Cutan Med Surg*. 2015;19:380-7.
8. Anwar J, Wrone DA, Kimyai-Assadi A, Alam M. The development of actinic keratosis into invasive squamous cell carcinoma: evidence and evolving classification schemes. *Clin Dermatol*. 2004;22:189-96.
9. US National Library of Medicine. Risk of squamous cell carcinoma on skin areas treated with ingenol mebutate gel, 0.015% and imiquimod cream, 5%. [cited 2022 Mar 08]. Available from: <https://clinicaltrials.gov/ct2/show/NCT01926496>.

10. Miola AC, Castilho MA, Schmitt JV, Marques MEA, Miot HA, et al. Contribution to characterization of skin field cancerization activity: morphometric, chromatin texture, proliferation, and apoptosis aspects. *An Bras Dermatol.* 2019;94:698–703.

Anna Carolina Miola \*, Hélio Amante Miot 

Department of Dermatology, Faculty of Medicine, Universidade Estadual Paulista, Botucatu, SP, Brazil

Corresponding author.

E-mail: [anna.c.miola@unesp.br](mailto:anna.c.miola@unesp.br) (A.C. Miola).

Received 11 March 2022; accepted 16 April 2022;

Available online 23 December 2022

<https://doi.org/10.1016/j.abd.2022.04.006>

0365-0596/ © 2022 Published by Elsevier España, S.L.U. on behalf of Sociedade Brasileira de Dermatologia. This is an open access article under the CC BY license (<http://creativecommons.org/licenses/by/4.0/>).

## Prevalence of filaggrin gene polymorphisms (exon-3) in patients with atopic dermatitis in a multiracial Brazilian population<sup>☆</sup>



Dear Editor,

Atopic dermatitis (AD) is a chronic, multifactorial disease whose clinical phenotype results from the interaction of genetic and environmental factors.<sup>1</sup> Immune dysregulation and skin barrier integrity determine its severity, predisposing to infections and antigen permeability.<sup>2</sup> It is a common reason for dermatological consultation, especially in childhood (<12 years) representing 25.8% of dermatological consultations.<sup>3</sup>

The gene encoding filaggrin (*FLG*) is highly polymorphic and is located in the region of the epidermal differentiation complex (1q21.3), encoding the most important proteins involved in skin barrier homeostasis. *FLG* is the main genetic factor associated with AD and its exon-3 transcribes most of the profilaggrin protein. Skin barrier alterations are present in AD patients without filaggrin changes; however, the presence of *FLG* variants leading to loss of function has been associated with clinical phenotypes such as persistent early-onset disease, asthma, and allergic sensitization.<sup>1,4</sup> Marked ethnic disparity has been observed in the frequency of *FLG* variants leading to loss of filaggrin function in AD.<sup>5</sup>

More than 60 variants in *FLG* leading to loss of filaggrin function have been identified in association with AD, with the most common among Europeans being c.1537C>T:R501X and 2282del4:S761Cfs\*36 and, in sub-Saharan Africans, c.9947C>G:S3316\*. Few studies have been carried out on Latin-American patients with AD. The objective of the present study was to assess the frequency of *FLG* variants (in exon-3) in AD patients to compare Brazilian and international populations and explore their clinical characteristics.

A cross-sectional study was carried out at the Dermatology Outpatient Clinic (FMABC; Santo André, São Paulo). Eighty patients with AD (Hanifin and Rajka's criteria) of both sexes were included and examined by an experienced dermatologist to assess disease severity (SCORAD, EASI) and to collect venous blood samples for laboratory analysis and

oral mucosa for genetic analysis. The participants/guardians signed a free and informed consent form.

The specimen collected for genetic analysis was obtained by swabbing the patients' mucosa of the inner cheek and placing it in a sterile test tube (Oragene Collector OG-500®, DNA Genotek Inc., Kanata, Ontario). It was submitted to sequencing using the Sanger method.

DNA extraction was performed using ethanol precipitation and a prepIT 2P reagent provided together with the Oragene kit.

Polymerase chain reaction (PCR) and its sequencing analysis were performed focusing on exon-3 to identify the most common genetic variants— c.1537C>T:R501X (rs61816761) and c.2282del4:S761Cfs\*36 (rs558269137) using validated primers from Thermo Fischer Scientific® (Applied Biosystems, Foster City, CA), (Hs00274028 forward: 5'CTA ACA CTG GAT CCC TGG TTC CTA 3' and reverse 5' CTG AGA CAG CAG AGC CAC CAA GA 3' and Hs00395823, forward: 5' CAG ACC TAT CTA CCG ATT GCT CGT 3' and reverse: 5' AAA TCA GGC ACTCGT CAC ACA CAG AA 3'). This strategy allowed the investigation of other variants in areas neighboring the target loci, but it did not cover the entire exon-3 coding region (Fig. 1). The PCR products were purified with DNA beads (Agencourt – AMPure XP-Beckman Coulter, Brea, CA). The purified samples, together with 10 μL of these primers, were used for the sequencing reaction. The sequencing cycle was performed with the Big Dye Terminator v3.1 kit (Thermo Fisher Scientific). The sequencing products were submitted to capillary electrophoresis on the ABI 3500 DNA Analyzer (Applied Biosystems, Foster City, CA). The sequencing data were evaluated with Seq A (14) software (Applied Biosystems, Foster City, CA). PROVEAN (Protein Variation Effect Analyzer) v1.1 was used to predict whether a protein sequence variation caused by a missense substitution would affect protein function (available at <https://provean.jcvi.org/index.php>).

The prevalence of each identified variant was compared to the Brazilian public database of genomic variants (ABraOm; hg38 – <https://abraom.ib.usp.br/>) with 1,171 samples from the population of the same region and an international database (gnomAD; v3.1.2 – <https://gnomad.broadinstitute.org/>) with 76,156 unrelated individuals of different ethnicities. The statistical significance was set at  $p \leq 0.001$ .<sup>6</sup>

The main demographic data, clinical severity, eosinophilia, and IgE levels are shown in Table 1. Most patients had moderate and severe AD (79%), elevated IgE levels (98%), and eosinophilia (68%).

<sup>☆</sup> Study conducted at the Centro Universitário Faculdade de Medicina do ABC, Santo André, SP, Brazil.