Case for diagnosis*

Jeane Jeong Hoon Yang¹ Cristiano Luiz Horta de Lima Júnior³ Dalila Filomena Mohallem² Antonio Jose Tebcherani¹

Thaís Abrão Cardoso¹ Maria do Rosário Vidigal¹

DOI: http://dx.doi.org/10.1590/abd1806-4841.20143045

CASE REPORT

A 70-year-old male patient, native of Ibitiara-BA but resident in Guarulhos for 42 years complained about discomfort, nasal obstruction, rhinorrhea and pruritus. He was referred to dermatology 3 months after his first visit to the primary health care center. Personal history: systemic arterial hypertension. Dermatological examination of the nose and nasal cavity revealed the presence of confluent papulonodular lesions. Some of the lesions were crusty (Figures 1 and 2). Smear was positive for *Mycobacterium leprae*. Serology for leishmaniasis, paracoccidioidomycosis fungi were culture for Anatomopathological examination showed: pseudoepitheliomatous hyperplasia, absence of granulomas, macrophages with wide vacuolated cytoplasm. Search for acid-alcohol resistant bacilli using Ziehl-Nielsen staining was positive (Figure 3).

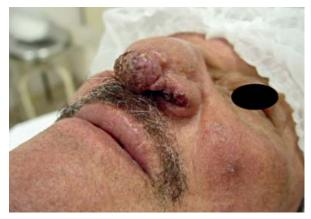

FIGURE 2: Nasal leprosy. Collapse of the nasal septum. Tumoral lesion with crusty surface at the end of the nasal dorsum

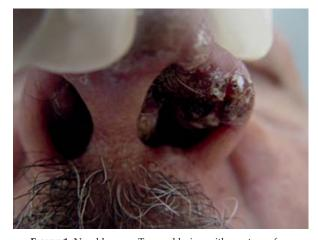

FIGURE 1: Nasal leprosy. Tumoral lesion with crusty surface within the nasal cavity

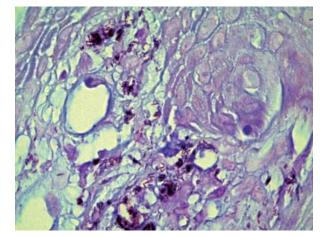

FIGURE 3: HE-1000x. Clumps of acid-fast bacilli within macrophages

Received on 09.08.2013.

- Approved by the Advisory Board and accepted for publication on 11.11.2013.

 * Study conducted at the Complexo Hospitalar Padre Bento de Guarulhos (CHPBG) Guarulhos (SP), Brazil. Conflict of interest: None Financial funding: None
- Complexo Hospitalar Padre Bento de Guarulhos (CHPBG) Guarulhos (SP), Brazil.
- Programa de Controle de Hanseníase do município de Guarulhos Guarulhos (SP), Brazil.
- Hospital Ipiranga São Paulo (SP), Brazil.

©2014 by Anais Brasileiros de Dermatologia

DISCUSSION

Hansen's bacillus has tropism for cooler parts of the body, such as the nasal septum, ear lobes, skin of extremities and testes, where temperature is ideal for its development. Multibacillary forms of leprosy are associated with nasal lesions. Dermatological examination shows infiltration, hansenomas, ulceration and perforation or suggestive and nonspecific changes, such as pallor of mucous membrane, congestion, vasculitis, crusting, atrophy and dryness. Ansal obstruction in lepromatous leprosy reflects granulomatous infiltration of the mucosa. In leishmaniasis, perforation and collapse of the nasal septum may occur as a result of the edematous infiltration of the supporting structures of the nose. Facial lesions in chronic forms of paracoccidioidomycosis originate by conti-

guity to mucosa, lymph node, and bone lesions or by hematogenous spread of primary pulmonary disease. This disease may also compromise the nasal pyramid and nasal septum.^{7,8} Other differential diagnoses of the condition in question are tuberculosis (a highly prevalent infection in Brazil), as well as sinus lymphoma and autoimmune diseases like Wegener's granulomatosis (which are more rare).9 Faced with this evidence, we made the diagnosis of lepromatous leprosy with exuberant nasal lesions. The patient remains in outpatient follow-up and is being treated with multibacillary multidrug therapy (MB-MDT), as established by the World Health Organization (WHO). He shows gradual improvement of mucocutaneous lesions. We emphasize the importance of the clinical picture of the nose for the clinical diagnosis of the disease.

Abstract: Hansen's disease is a chronic infecto-contagious disease caused by Mycobacterium leprae. The bacillus prefers low-temperature areas and the nose is usually the initial site of lesions. Transmission of the bacilli occurs by nasal and oropharyngeal secretions, and through solutions of continuity of the skin and/or mucosae. Nasal manifestations are found in the later stages of the disease.

Keywords: Nose deformities, acquired; Leprosy; Respiratory mucosa

REFERENCES

- Sampaio SAP, Rivitti EA. Hanseníase. In: Sampaio SAP, Rivitti EA. Dermatologia. Sao Paulo: Artes Médicas; 2008. p. 626-51.
- Brasil. Ministério da Saúde. Departamento Nacional de Saúde. Serviço Nacional de Lepra. Manual de Leprologia. Rio de Janeiro: Ministério da saúde; 1960. 140 p. [20 Mar 2013]. Disponível em: http://bvsms.saude.gov.br/bvs/publicacoes/manual_ leprologia.odf
- Brasil. Ministério da Saúde. Secretaria de Vigilância em Saúde. Manual de Prevenção de Incapacidades. 3a ed., rev. e ampl. Cadernos de prevenção e reabilitação em hansemase; n. 1, Brasília: Ministério da Saúde; 2008. 24 p. [acesso 22 Mar 2013]. Disponível em: http://pt.scribd.com/doc/16644148/Manual-de-Prevenção-das-Incapacidades-Fisicas-em-Hanseniase
- Nery JA, Schreuder PA, de Mattos PC, de Mendonça LV, Tardi RT, de Mello S, et al. Hansen's disease in a general hospital: uncommon presentations and delay in diagnosis. J Eur Acad Dermatol Venereol. 2009;23:150-6.
- Souza RT, Talhari AC, Talhari S. Manifestações Ótorrinolaringológicas. In: Talhari S, Neves RG, Penna GO, Oliveira MLVDR. Hanseníase. Manaus: Tropical; 2006. p. 81-6.
- Llanos-Cuentas EA, M arsden PD, Lago EL, Barreto AC, Cuba CC, Johnson WD. Human mucocutaneous leishmaniasis in Três Braços, Bahia-Brazil. An area of Leishmania braziliensis braziliensis transmission. II. Cutaneous disease. Presentation and evolution. Rev Soc Bras Med Trop 1984;17:169-77.

- Shikanai-Yasuda MA, Telles Filho FQ, Mendes RP, Colombo AL, Moretti LM, et al. Guideliness in paracoccidioidomycosis. Rev Soc Bras Med Trop. 2006;39:297-310.
- Marques SA, Cortez DB, Lastória JC, Camargo RMP, Marques MEA. Paracoccidiodomicose: freqüência, morfología e patogênese de lesões tegumentares. An Bras Dermatol. 2007;82:411-7.
- Lima BMM, Rios JES, Steckelberg R, Nascimento D, Souza HS. Linfoma de seios paranasais: relato de caso e revisão de literatura. Estudos. 2006;33:863-71

MAILING ADDRESS:
Jeane Jeong Hoon Yang
Av. Emilio Ribas, 1819
Gopoúva
07051-000 - Guarulhos - SP - Brazil
Brazil
E-mail: jeanejhy@uol.com.br

How to cite this article: Yang JJH, Mohallem DF, Cardoso TA, Lima Jr CLH, Tebcherani AJ, Vidigal MR. Case for diagnosis. Lepromatous leprosy with nasal lesion: exuberant clinical presentation. An Bras Dermatol. 2014;89(5):837-8.