

dermatofibrosarcoma protuberans, atypical fibroxanthoma, and leiomyosarcoma.<sup>2</sup> The extremities are the most common sites of involvement, especially the lower limbs. However, any area of the body can be affected, and approximately 10-15% are located in the tissue of the head and neck.<sup>5</sup> For diagnosis, histopathology study associated to the immunohistochemistry are necessary.<sup>5</sup> The basis of treatment is total surgical resection of the tumor with wide safety margins. An adjuvant radiotherapy is important to improve local control, especially in high-grade lesions and in patients with compromised surgical margin after broad excision. Even 50% of cases show distant metastasis (usually lung and lymph nodes) with common recurrence.<sup>1</sup> □

#### REFERENCES

1. Tupinambá WL, Schettini RA, Souza Júnior J, Schettini APM, Rodrigues CAC, Oliveira FS. Mixofibrossarcoma: relato de caso. *An Bras Dermatol.* 2011;86:S110-3.
2. Siqueira RC, Jardim ML, Bandeira V, Ferreira RMC, Montenegro LT, Guimarães P, et al. Malignant fibrous histiocytoma of the extremity: a case report. *An Bras Dermatol.* 2004;79:569-73.
3. Srikanth D, Devi V, Polishetty N, Singh D. Subcutaneous Benign Fibrous Histiocytoma: Rare Presentation on Cheek-Case Report and Review of Literature. *J Maxillofac Oral Surg.* 2016;15:282-6.
4. Kim JI, Choi YJ, Seo HM, Kim HS, Lim JY, Kim DH, et al. Case of Pleomorphic Dermal Sarcoma of the Eyelid Treated with Micrographic Surgery and Secondary Intention Healing. *Ann Dermatol.* 2016;28:632-636
5. Fleury Jr LFF, Sanches Jr JA. Sarcomas cutâneos primários. *An Bras Dermatol.* 2006;81:207-21.

**How to cite this article:** Paiva ACG, Morgado de Abreu MAM, Souza MP. Undifferentiated pleomorphic sarcoma. *An Bras Dermatol.* 2018;93(1):154-5.



## Methotrexate-induced mucositis with extra-mucosal involvement after accidental overdose\*

Greice Rampon<sup>1</sup>

Valéria Magalhães Jorge<sup>2</sup>

Caroline Henkin<sup>1</sup>

Hiram Larangeira de Almeida Jr.<sup>3</sup>

DOI: <http://dx.doi.org/10.1590/abd1806-4841.20186687>

Dear Editor,

Methotrexate (MTX) in low weekly doses is a first-line therapy for inflammatory diseases, such as moderate to severe psoriasis and rheumatoid arthritis<sup>1,2</sup> due to its effectiveness, low cost and ease

of use. Severe acute toxicity is rare and presents with mucositis, skin ulceration and pancytopenia.<sup>2</sup> Factors such as age, drug interaction, individual susceptibility and comorbidities can contribute to the development of toxicity.<sup>3</sup> However, the most common cause is a daily accidental ingestion, rather than weekly dose of methotrexate. The regular monitoring and the selection of patients for the use of this medication, appropriate counseling about drug interactions, adverse effects, as well as instructions on self-medication are essential to prevent complications. Misunderstanding about its use may lead to severe toxicity and even death.

A 43-year-old woman recently diagnosed with rheumatoid arthritis has accidentally taken 15 mg of methotrexate daily, rather than weekly, for 9 consecutive days. She developed severe oral mucositis along with papules with central necrosis in the presternal region (Figure 1). Interestingly, areas of pressure were markedly involved (Figure 1). Laboratory tests showed pancytopenia (10.5 Hb, 1.940 leukocytes, 95.000 platelets) and hepatic dysfunction (AST 131 UI, ALT 200 IU). Light microscopy of the oral mucosa and the affected skin showed epidermal basal necrosis with discreet and superficial inflammatory infiltrate (Figure 2). The patient showed significant clinical and laboratory improvement after suspension of medication and replacement of folic acid (Figure 1).

Methotrexate is generally administered once weekly to patients, with doses ranging from 7.5 to 25 mg/week. At the doses typically used, this medication has an anti-inflammatory effect as it increases the levels of intracellular adenosine. When used at high doses in oncology, it has anti-metabolic effects on cells with a high mitotic activity.<sup>2</sup> Although safe and widely used in low doses, it is not free from side effects, which often lead patients to discontinuing the medication.<sup>4</sup> The side effects of MTX are mainly gastrointestinal intolerance and hepatotoxicity. Although rare, some severe manifestations have been reported such as cypopenia, mucocutaneous toxicity, pneumonitis, neurotoxicity and nephropathy.<sup>5</sup> The presence of oral mucositis, cutaneous ulcerations and pancytopenia (which may be followed by sepsis) suggest severe acute toxicity, since the drug inhibits rapid cell turnover.<sup>2</sup>

Pancytopenia presents within the first 10 days of treatment. It is dose dependent but occasionally it may be idiosyncratic. Mucositis usually occurs within the first 7 days of administration, prior to the onset of pancytopenia, as the accumulation of MTX is higher in mucosal epithelial cells than in the bone marrow stem cells.<sup>2,4,5</sup> Cutaneous involvement usually appears with mucositis. Its mechanism of action has been associated with direct drug toxicity in epithelial cells<sup>2</sup>, as seen in our patient. Histologically, this toxicity is evidenced by severe keratinocyte necrosis.<sup>1</sup>

The most common causes of acute MTX toxicity are dose errors and the concomitant use of medications, such as nonsteroidal anti-inflammatory drugs. Other factors, as renal function impairment, high alcohol intake, infections and advanced age may be involved, but overdose (daily dose instead of weekly dose) was the most common cause of acute MTX toxicity in reported cases.<sup>2</sup> Prior to starting treatment with MTX, patients should be regularly monitored with renal, liver function tests, complete blood count. The patient's age, the prevalence of comorbidities, the use of medications should be considered. It also requires knowledge of how often and

Received on 10.11.2016.

Approved by the Advisory Board and accepted for publication on 23.01.2017.

\* Work performed at the Pontifícia Universidade Católica do Rio Grande do Sul (PUC- RS) and Universidade Federal de Pelotas (UFPEL) - Pelotas (RS), Brazil.

Financial support: None.

Conflict of interest: None.

<sup>1</sup> Dermatology Service, Pontifícia Universidade Católica do Rio Grande do Sul (PUC- RS) - Porto Alegre (RS), Brazil.

<sup>2</sup> Discipline of Pathology, Universidade Federal de Pelotas (UFPEL) - Pelotas (RS), Brazil.

<sup>3</sup> Discipline of Dermatology - Universidade Federal de Pelotas (UFPEL) - Pelotas (RS), Brazil.

MAILING ADDRESS:

Hiram Larangeira de Almeida Jr.

E-mail: [hiramalmeidajr@hotmail.com](mailto:hiramalmeidajr@hotmail.com)

©2018 by Anais Brasileiros de Dermatologia





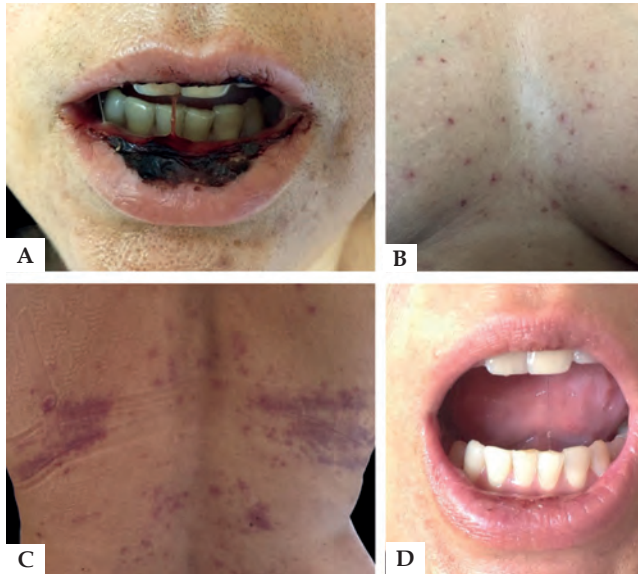

**FIGURE 1:** **A:** severe oral mucositis with hemorrhagic crusts **B:** papules with central necrosis in the pre-sternal region. **C:** involvement in areas of pressure. **D:** significant improvement after suspension of medication and replacement of folinic acid



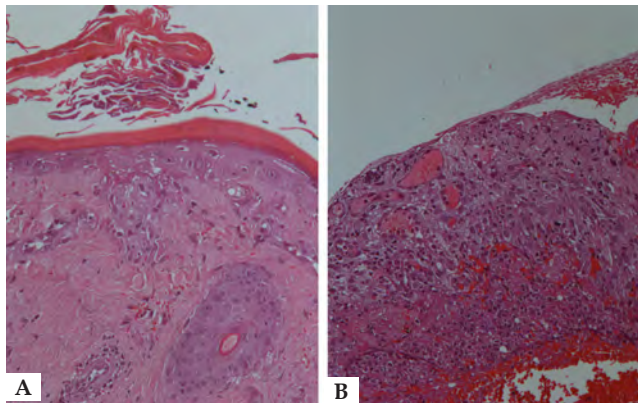

**FIGURE 2:** Light microscopy with necrosis of epidermis **A:** and oral mucosa **B:** Hematoxylin & eosin, X400

how much of a medication should be given.<sup>1</sup>

MTX is an excellent therapeutic option for the treatment of inflammatory diseases, such as rheumatoid arthritis and psoriasis. However, due to its effectiveness and convenient posology, it can be indiscriminately used. Serious morbidity and potential mortality associated with acute toxicity justify the need for adequate guidance by the physicians and regular monitoring of patients receiving this type of therapy. It is of outmost importance that dermatologists are aware of a frequent misunderstanding about the dosage (daily instead of weekly dose). □

## REFERENCES

1. Delyon J, Ortonne N, Benayoun E, Moroch J, Wolkenstein P, Sbidian E, et al. Low-dose methotrexate-induced skin toxicity: Keratinocyte dystrophy as an histologic marker. *J Am Acad Dermatol*. 2015;73:484-90.
2. Yélamos O, Català A, Vilarrasa E, Roé E, Puig L. Acute severe methotrexate toxicity in patients with psoriasis: a case series and discussion. *Dermatology*. 2014;229:306-9.
3. Troeltzsch M, von Blohn G, Kriegelstein S, Woodlock T, Gassling V, Berndt R, et al. Oral mucositis in patients receiving low-dose methotrexate therapy for rheumatoid arthritis: report of 2 cases and literature review. *Oral Surg Oral Med Oral Pathol Oral Radiol*. 2013;115:e28-33.
4. Romão VC, Lima A, Bernardes M, Canhão H, Fonseca JE. Three decades of low-dose methotrexate in rheumatoid arthritis: Can we predict toxicity? *Immunol Res*. 2014;60:289-310.
5. Ataíde DST, Esmanhoto LDK, Karin AH, Guerra IRC, Guimarães CCG, Mortiz S. Ulceration of Psoriatic plaques- cutaneous adverse effects of high dose methotrexate in psoriasis: a report of three cases. *An Bras Dermatol* 2003; 78: 749-53.

*How to cite this article:* Rampon G, Henkin C, Jorge VM, Almeida Jr. HL. Methotrexate-induced mucositis with extra-mucosal involvement after accidental overdose. *An Bras Dermatol*. 2018;93(1):155-6.

## Urban American cutaneous leishmaniasis\*

Francisca Regina Oliveira Carneiro<sup>1</sup>  
 Gabriela Athayde Amin<sup>1</sup>  
 Lorena de Britto Pereira Cruz<sup>1</sup>  
 Belkis Azevedo Daher<sup>1</sup>

DOI: <http://dx.doi.org/10.1590/abd1806-4841.20186713>

Dear Editor,

American cutaneous leishmaniasis (ACL) is a dermatozoonosis of wide distribution and great incidence in the Brazilian territory. It is caused by several protozoa of the genus *Leishmania* and is transmitted by the bite of phlebotomine sandflies.<sup>1</sup>

Received on 14.11.2016.

Approved by the Advisory Board and accepted for publication on 06.02.2017.

\* Work performed at Universidade do Estado do Pará (UEPA) - Belém (PA), Brazil.

Financial support: None.

Conflict of interest: None.

<sup>1</sup> Dermatology Service, Universidade do Estado do Pará (UEPA) - Belém (PA), Brazil.

MAILING ADDRESS:

Belkis Azevedo Daher

E-mail: belkisdaher@gmail.com

©2018 by Anais Brasileiros de Dermatologia

CC BY-NC