# HYPERSEXUALITY FOLLOWING BILATERAL THALAMIC INFARCTION

# Case report

Eduardo G. Mutarelli<sup>1</sup>, Antonio M.P. Omuro<sup>2</sup>, Tarso Adoni<sup>2</sup>

ABSTRACT - Hypersexuality is a rare but well recognized condition following brain injury. It has been described secondarily to dysfunction in the hypothalamus, the temporal and frontal lobes. We report a 63 year-old man that developed neuropsychological disturbances with hypersexuality as a prominent feature, disinhibition and moderate memory loss, hypersomnia and irritability after a bilateral paramedian thalamic infarction. A SPECT showed frontal hypoperfusion. We believe that these findings are expression of frontal-subcortical circuits dysfunction, particularly the orbitofrontal circuit, secondary to dorso medial thalamic infarction which probably plays a role in the determination of human sexual behavior. This case favors a thalamic modulation of frontal function.

KEY WORDS: hypersexuality, disinhibition, behavior, paramedian thalamic infarction, frontal-subcortical circuits.

#### Hiperssexualidade após infarto talâmico bilateral: relato de caso

RESUMO - Hiperssexualidade é uma condição rara mas bem reconhecida após lesão do sistema nervoso central. A literatura medica registra casos secundários a disfunção do hipotálamo, do lobo temporal e do lobo frontal. Relatamos o caso de um homem de 63 anos de idade que desenvolveu alterações neuropsicológicas com hiperssexualidade como característica mais proeminente, desinibição, moderada perda de memória, hipersonia e irritabilidade após infarto talâmico paramediano bilateral. O SPECT evidenciou hipoperfusão frontal. Nós acreditamos que esses achados sejam expressão da disfunção de circuitos córtico-subcorticais frontais, particularmente do circuito órbito-frontal, secundária ao infarto dorsomedial do tálamo, que provavelmente desempenha papel relevante na determinação do comportamento sexual humano. Este caso favorece uma possível função moduladora do tálamo sobre os circuitos córtico-subcorticais frontais.

PALAVRAS-CHAVE: hipersexualidade, desinibição, comportamento, infarto talâmico paramediano, circuitos córtico-subcorticais.

Hypersexuality and alteration of sexual preference have been recognized as rare consequences of brain injury<sup>1</sup>. Their occurrence provides important clues for understanding the anatomy and physiology of human sexual behavior. Lesions in the structures such as the amygdala, the hypothalamus, the temporal and frontal lobes have been described in association to these symptoms<sup>1</sup>. Lesion in the frontal lobe has been referred as an anatomical site that produces true hypersexuality while the other structures are more related to changes of sexual preference<sup>1,2</sup>. Frontal-subcortical circuits are implicated in the determ i-

nation of many aspects of human behavior<sup>3</sup> thus raising the question wether sexuality could be one of them. Such circuits involve several structures such as striatum, globus pallidus, substance nigra and thalamus. Evidence that frontal-subcortical circuits mediate a given behavior is provided by the observation that lesions in circuit related structures alter such behavior<sup>3</sup>.

We reporta patient with bilateral thalamic lesion due to ischemic stroke presenting with neuropsychological disturbances represented mainly by hypersexuality, associated to frontal hypoperfusion.

<sup>&</sup>lt;sup>1</sup>MD, PhD, Department of Neurology, School of Medicine, University of São Paulo, São Paulo SP, Brazil (FMUSP); <sup>2</sup>MD, Department of Neurology FMUSP.

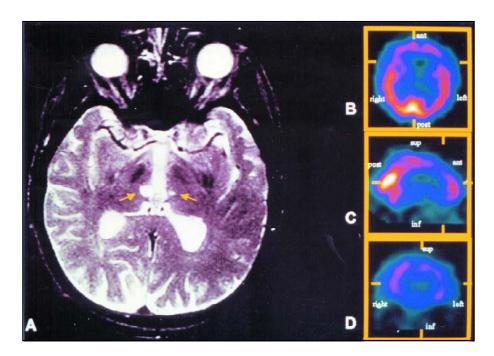

Fig 1. A) MRI with T2 weighted images, with arrows pointing to the infarcted areas corresponding to the thalamic paramedian territory; B), C) and D) SPECT showing bilateral frontal hypoperfusion (transverse, sagital and coronal sections, respectively).

#### **CASE**

A 63-year-old right handed man presented with a sudden loss of consciousness. His previous history was remarkable for arterial hypertension, myocardial infarction and the placement of a coronary artery bypass graft. His behavior was unremarkable, he was circumspect. Upon examination in the same day he was drowsy and a mild left hemiparesis was noted. Magnetic resonance imaging (MRI) revealed infarction in the territory of paramedian thalamic artery (Fig 1A). In the following weeks he recovered slowly and a behavior disorder became evident, characterized by hypersexuality, desinhibition and anterograde amnesia. He requested intercourse with his wife many times a day and started propositioning other women thus embarrassing his family. No change in sexual preference was present. Abnormal irritability and hypersomnia were also noted. A neuropsychologic testing revealed a moderate memory loss, mainly for recent events (Wechsler memory scale was 52 delay recall 52, visual 73, verbal 61)4. There were no disturbances in language, executive functions, motor programming or constructional abilities (normal Wisconsin Card Sorting Test, Benton Test, Benton and Hamsher Multilingual Aphasia Examination and Raven's Coloured Progressive Matrices)4. A single-photon emission computed tomography (SPECT) showed bilateral frontal hypoperfusion (Fig 1B, C and D). The hypersexuality did not respond to neuroleptic drugs or carbamazepine. We have never tried testosterone inhibitors because the risk of trh rombosis. The patient behavior remained unmodified for the following 9 years, but his memory improved.

## DISCUSSION

Herein we present a case of a bilateral thalamic infarction. The corresponding ischemic area comprises the paramedian territory (retromamillaryor thal-

amo-perforate pedicle)5. This area usually includes the paramedian part of upper midbrain and thalamus, including most of the dorsalmedial nucleus, intralaminar nuclear group, mamillothalamic tract and the superior part of red nucleus<sup>6</sup>. In some cases one single unilateral pedicle on one side may supply the paramedian territory on both sides and the corresponding infarct may be bilateral, as observed in our case. The typical form of presentations a sudden loss of consciousness, confusion, vertical gaze disorders, sometimes associated to blepharospasm, hemiparesis and hemiataxia. Variable neuropsychological disturbances can be found such as memory impairment, dysphasia, hemineglect, visuospatial processing disturbances and behavioral disorders<sup>5-7</sup>. The latter consists of a mixture of aggressiveness with apathy, but disinhibition and mania may also be found8,9. Utilization behavior, usually seen in frontal lobe lesions, was also described<sup>10</sup>. Gentilini et al.<sup>9</sup> reported eight cases of paramedian infarction. Among them, four patients presented with bulimia. One of them showed a behavioral disturbance described as inappropriate, alternating "periods of fretfulness with periods of silly cheerfulness, when she ostentatiously kissed and hugged her husband in the presence of other people and indulged in coarse and inappropriate jokes about the physicians". This finding could be interpreted as a sign of hypersexual behavior. Nevertheless, to the present date, no case of hypersexuality as a prominent feature has been reported.

The frontal hypoperfusion observed in our case

is similar to several cases of paramedian infarcts described<sup>8,11,12</sup>, and support the frontal dysfunction forwardby thalamic lesion. Moreover, some of the neuropsychological disturbances were similar to those present in frontal syndromes. These findings contributed to support current theories about the functioning of frontal-subcortical circuits<sup>3,13-17</sup>. It raises the question about whether the hypersexuality in our patient could or not correspond to a dysfunction in one of these circuits.

Cummings<sup>3</sup> p roposed that frontal-subcortical circuits are implicated in mediating behavioral alterations when (1) lesions in several circuit-related structures produce a similar behavioral disorder, (2) the behavioral syndrome is not commonly seen with lesions in other brain regions and (3) simultaneous lesions in several circuit structures produce analogous rather than additive effects<sup>18</sup>. Indeed, improper sexual remarks or gestures and other antisocial acts may be part of an orbitofrontal syndrome, although overt sexual aggression is rare<sup>13-15</sup>. Cases of hypersexuality have been described as a consequence of medial basal frontal structures<sup>1</sup>. However, hypersexuality has been found in other than frontal lesions<sup>1</sup>, mainly in the temporal lobe<sup>16</sup> and other limbic structures such as the hypothalamus. It is well known that the medialdorsal nucleus has large connections with limbic structures parallel to frontal connections. The thalamus is poised at the interface of the medial-temporal circuit and frontal-subcortical circuits, causing difficulties in establishing which of the circuits is affected in a given thalamic lesion<sup>14</sup>. The frontal hypoperfusion present in our patient could be only an unrelated finding, not necessarily indicating association between frontal-subcortical dysfunction and hypersexuality.

However, some evidences in the literature lead us to conclude that, in our case, frontal-subcortical circuits are more likely to be implicated in the pathogenesis of hypersexuality: (1) PET studies<sup>1</sup> have demonstrated that medial thalamic infarctions show occipital and frontal hypometabolism (as in this case) while temporal hypometabolism is seen in posterior thalamic infarcts (absent here). (2) There are descriptions of sexual disturbances in patients with Parkinson's disease who start receiving levodopa therapy<sup>1,17</sup> suggesting a participation of striatal connections in these symptoms. Other diseases related to corticalsubcortical dysfunction may also show hypersexual behavior such as Huntington's disease and Gilles de La Tourette syndrome<sup>1</sup>. A case of capsulo-lenticular hematoma with hypersexuality was also described<sup>18</sup>. (3) Limbic structures have been described associated to alterations of sexual preferences (homosexuality, pedophilia, fetishism) rather than to the true hypersexuality found in frontal lesions<sup>1,19,20</sup>. All these facts, in addition to the evidences present in our case suggests that the thalamus plays an important role in the control of human sexual behavior mediated by frontal-subcortical circuits.

**Acknowledgement** – We thank C. Buchpiguel, MD, A. Osawa, MD and C.R. Ono, MD for the helpinprocessing the images.

### **REFERENCES**

- Graff-RadfordNR, Damasio H, Yamada T, Eslinger PJ, Damsio AR. Nonhaemorragic thalamic infarction: clinical, neuropsychological and electrophysiological findings in four anatomical groups defined by computerized tomography. Brain 1985;108:485-516.
- Eslinger PJ, Warner GC, Grattan LM, Easton JD. "Frontal lobe" utilization behavior associated with paramedian thalamic infarction. Neurology 1991;41:450-452.
- Castaigne P, Lhermitte F, Buge A, Escourolle R, Hauw JJ, Lyon-Caen O. Paramedian thalamic and midbrain infarcts: clinical and neuropathological study. Ann Neurol 1981;10:127-148.
- Lesak MD. Neuropsychological assessment, 3rd ed. New York: Oxford University Press, 1995.
- Bogousslavsky J, Ferrazzini M, Regli F, Assal G, Tanabe H, Delaloye-Bischof A. Manic delirium and frontal-like syndrome with paramedian infarction of the right thalamus. J Neurol Neurosurg Psychiatry 1988:51:116-119
- Bogousslavsky J, Regli F, Uske A. Thalamic infarcts: clinical syndromes, etiology and prognosis. Neurology 1988;38:837-848.
- Gentilini M, Renzi E, Crisi G. Bilateral paramedian thalamic artery infarcts: report of eight cases. J Neurol Neurosurg Psychiatry 1987; 50: 900, 909
- Blumer D, Benson DF. Personality changes with frontal and temporal lobe lesions. In Benson DF, Blumer D (eds). Psychiatric aspects of neurologic disease. New York: Grume and Stratton, 1975:151-169.
- Gautier-Smith PC. Cerebral dysfunction and disorders of sexual behavior. Rev Neurol (Paris) 1980;136:311-319.
- Donnet A, Schmitt A, Poncet M, Graziani N, Grisoli F. Hallucinations of supernumerary limbs, left hemineglect and hypersexuality in a case of right capsulo-lenticular hematoma. Rev Neurol (Paris) 1999;153: 587-90.
- Reitman F. Orbital cortex syndrome following leucotomy. Am J Psychiatry 1946;103: 238-241.
- Sandson TA, Daffner KR, Carvalho PA, Mesulan MM. Frontal lobe dysfunction following infarction of the left-sided medial thalamus. Arch Neurol 1991;48:1300-1303.
- Blakemore SJ, Rees G, Frith CD. How do we predict the consequences of our actions? A functional imaging study. Neuropsychologia 1998; 36:521-529.
- Monga TN, Monga M, Raina MS, Hardjasudarma M. Hypersexuality in stroke. Am J Phys Med Rehabil 1986;67:415-417
- Murad A. Orbitofrontal syndrome in psychiatry. Encephale 1999;25: 634-637
- Miller BL, Cummings JL, McIntyre H, Ebers G, Grode M. Hypersexuality or altered sexual preference following brain injury. J Neurol Neurosurg Psychiatry 1986;49:867-873.
- Szelies B, Herholz K, Pawlik G, Karbe H, Hebold I, Heiss W. Widespread functional effects of discrete thalamic infarction. Arch Neurol 1191;48:178-182.
- Cummings JL. Frontal-subcortical circuits and human behavior. Arch Neurol 1993;50:873-880.
- Uitti RJ, Tanner CM, Rajput AH, Goetz CG, Klawans HL, Thiessen B. Hypersexuality with antiparkinsonian therapy. Clin Neuropharmacol 1989;12:375-383.
- Van der Werf YD, Witter MP, Uylings HB, Jolles J. Neuropsychology of infarctions in the thalamus: are view. Neuropsychologia 2000;38: 613-627.