



CASE REPORT

Transoral robotic supraglottic partial laryngectomy: report of the first Brazilian case [☆]



Laringectomia parcial supraglótica transoral robótica: relato do primeiro caso brasileiro

Claudio Roberto Cernea^{a,b,*}, Leandro Luongo Matos^{a,*},
Dorival de Carlucci Junior^a, Fernando Danelon Leonhardt^c,
Leonardo Haddad^c, Fernando Walder^c

^a Universidade de São Paulo (USP), Faculdade de Medicina, Disciplina de Cirurgia de Cabeça e Pescoço, São Paulo, SP, Brazil

^b Hospital Israelita Albert Einstein, São Paulo, SP, Brazil

^c Universidade Federal de São Paulo (UNIFESP), Disciplina de Otorrinolaringologia - Cirurgia de Cabeça e Pescoço, São Paulo, SP, Brazil

Received 14 December 2015; accepted 16 January 2016

Available online 3 May 2016

Introduction

In the past decade, we have witnessed the introduction and dissemination of transoral robotic surgery for the treatment of tumors, mainly of the oropharynx and larynx. The use of robotic surgery improves visualization of the operative field due to its three-dimensional image and enhances the surgeon's dexterity due to bimanual control of the robotic arms. Furthermore, the assistant contributes with suction and tissue traction, which leads to the use of four instruments during surgery, something impossible during a transoral resection through laryngoscopy, for instance.¹ Therefore,

the technique makes the approach truly minimally invasive, especially in the case of supraglottic partial laryngectomy, in which the conventional open approach inevitably leads to protective tracheostomy and feeding tube use, sometimes for prolonged periods. The robotic access, however, allows for early feeding without the need of a tube, and also eliminates the need for tracheostomy in many cases, as the rates of aspiration, fistulas, or other complications are significantly reduced when compared with conventional surgery and with oncologic and functional results that are quite similar between the two techniques.²

Therefore, this study reports the first case of supraglottic partial laryngectomy performed by transoral robotic surgery in Brazil, as well as documents the late oncologic and functional results (Approved by the Research Ethics Committee under No. 228/14).

Case report

A 57-year-old female patient was evaluated for a four month complaint of odynophagia; she was a long-term smoker (30 pack-years) and a non-alcoholic. Physical examination revealed no lesions at the oroscopy and no palpable

[☆] Please cite this article as: Cernea CR, Matos LL, de Carlucci Junior D, Leonhardt FD, Haddad L, Walder F. Transoral robotic supraglottic partial laryngectomy: report of the first Brazilian case. Braz J Otorhinolaryngol. 2018;84:660–64.

* Corresponding authors.

E-mails: cerneamd@uol.com.br (C.R. Cernea),
lmatos@amchan.com.br (L.L. Matos).

Peer Review under the responsibility of Associação Brasileira de Otorrinolaringologia e Cirurgia Cérvico-Facial.

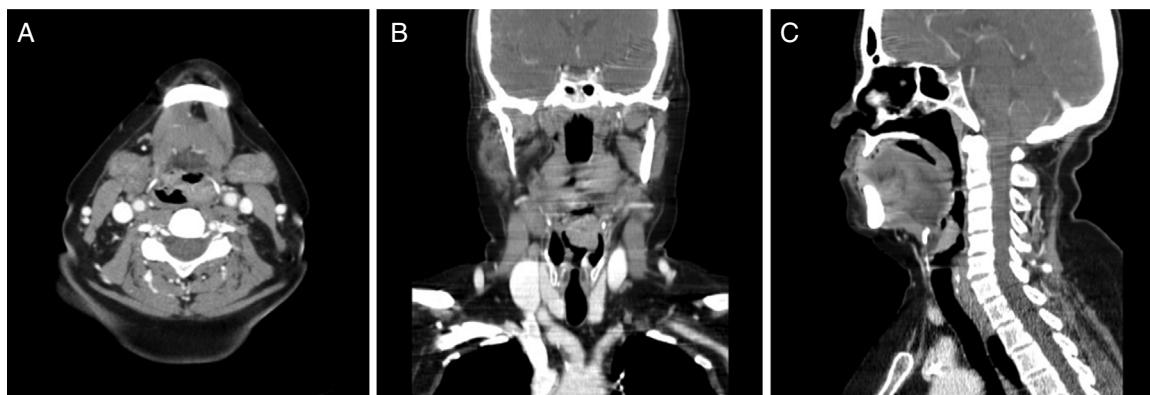

Figure 1 Computed tomography depicting a vegetative lesion in the epiglottis and affecting the left aryepiglottic fold in the axial (A), coronal (B), and sagittal (C) views.

cervical lymph nodes. The nasofibrolaryngoscopy identified a large vegetating lesion affecting the entire epiglottis and extending to the left aryepiglottic fold, but not affecting the arytenoid fold or the left ventricular fold; both vocal folds were still mobile.

An incisional biopsy revealed that the lesion was a moderately differentiated squamous cell carcinoma (SCC). Assessment by computed tomography (Fig. 1) showed that the lesion had limits compatible with the laryngoscopy, without pre-epiglottic space involvement and without cervical lymph nodes suggestive of metastases. There was no evidence of pulmonary metastases; the search for a second primary tumor through high digestive endoscopy with chromoendoscopy was negative, and the cancer was staged as T2N0M0 (stage II).

The patient then underwent a transoral robotic supraglottic partial laryngectomy using the *da Vinci SI Surgical System*[®] (Intuitive Surgical[®]; Sunnyvale, California, United States) equipment (Fig. 2). The procedure was uneventful, lasted 158 minutes, had a 50-mL blood loss and the resection had clear intraoperative frozen section margins. There was no need for tracheostomy and the patient was extubated in the operating room under endoscopic view. Also, the use of a parenteral feeding tube was not necessary, and the patient received a thickened liquid diet on the second post-operative day, without evidence of aspiration. The length of hospital stay was three days. Definitive anatomopathological analysis disclosed a moderately differentiated SCC without perineural or angiolymphatic invasion with margins free of tumor.

After 24 postoperative days, the patient underwent uneventful selective cervical dissection of levels II, III, and IV bilaterally and histopathological analysis found no metastases in 57 dissected lymph nodes; she was discharged within 72 hours.

There was no indication for adjuvant treatment, and the patient remains on outpatient follow-up, with no evidence of disease, with a normal diet and no voice alterations at 42 months of follow-up.

Discussion

Since the first published work by Weinstein in 2007³ with the description of the first three cases, other centers began

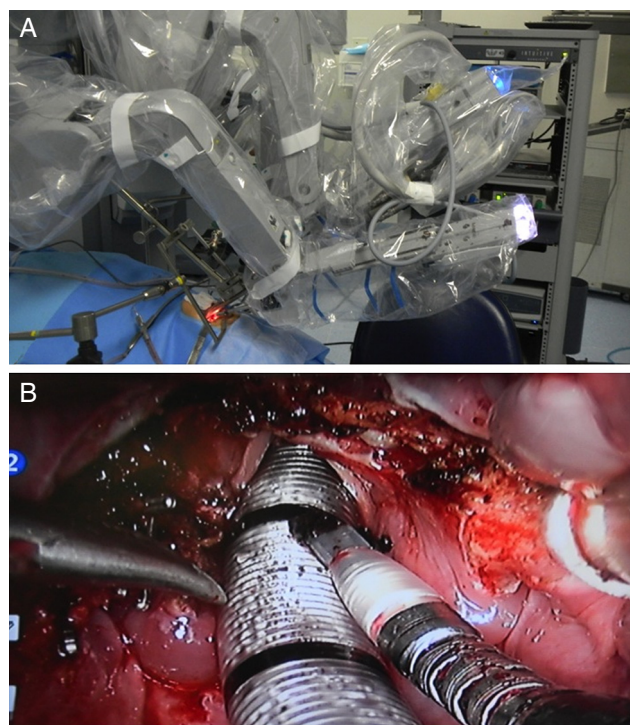

Figure 2 Intraoperative period. (A) Positioning of robotic arms and optical sensor; (B) surgical wound appearance after supraglottic laryngectomy.

to perform supraglottic laryngectomy using the transoral robotic approach, but the number of reported cases is still low. The largest series in the literature included 84 surgeries performed in seven French services.¹ The authors demonstrated that the mean time of parenteral tube use was eight days and 24% of patients resumed oral intake 24 hours after the procedure. Only 24% of patients required a tracheostomy, but there was aspiration pneumonia in 23% of cases, including one death for that reason. Postoperative bleeding occurred in 15 patients and 51% of the patients required adjuvant radiotherapy due to the anatomopathological findings, but there is no description in this study of the oncologic outcomes in these patients.

Therefore, a systematic review in the Medline database until September 2015 (using the key words [“laryngectomy”

Table 1 Results of the systematic review of published cases of robotic supraglottic partial laryngectomy due to squamous cell carcinoma.

Study	n	Age (years)	Primary lesion	cT	cN	Neck Dissection	Margins
Weinstein 2007 ³	3	59 59 69	Supraglottic	T2 T2 T3	N0 N0 N0	Yes Yes Yes	Free Free Free
Alon 2012 ⁴	7	72 51 45 57 67 67 71	Supraglottic	T2 T1 T3 T2 T2 T1 T2	N1 N0 N0 N0 N2b N1	Yes Yes Yes Yes Yes Yes Yes	Free Free Free Free Free Free Free
Ozer 2012 ¹⁰	13	58 (mean)	EP (100%) AEF (76.9%) VF (23%) BT (23%) EP (15.3%) PS (15.3%)	1 T1 10 T2 2 T3	11 N0 2 N2b	Yes (all)	Free (all)
Ansarin 2013 ⁵	10	68 (mean)	Supraglottic	2 T1 6 T2 2 T3	6 N0 4 N+	40%	Positive in 40% of patients
Lallemant 2013 ⁸	10	64 67 75 63 60 50 59 60 67 51	EP/AEF EP EP EP/AEF EP/AEF/BT VF AEF AEF/VF/AT AT/AEF AEF/VF	T2 T2 T1 T1 T2 T1 T1 T2 T2 T2	N2c N1 N0 N0 N2b N0 N0 N0 N0 N0	Yes Yes Yes Yes Yes Yes Yes Yes Yes Yes	Free Free Free Free Free Free Positive Free Free Positive
Mendelsohn 2013 ⁹	18	ND	Supraglottic	5 T3/4a 13 T1/2		6 NDis 12 SL	Free in all cases
Park 2013 ¹¹	16	66 (mean)	10 EP 4 AEF 2 VF	7 T1 5 T2 4 T3	9 N0 3 N1 3 N2b 3 N2c	Yes (No for 2 cases of EP T1N0)	Positive in 2 cases (12%)
Durmus 2014 ⁶	1	45	EP/VF	T2	N0	Yes	ND
Kayhan 2014 ⁷	13	60 (mean)	Supraglottic	4 T1 9 T2	9 N0 3 N2c 1 N3	Yes (all)	Free in all cases
Perez-Mitchel 2014 ¹²	1	68	VF	T2	N0	No	Positive
Razafindranaly 2015 ¹	84	59 (mean)	Supraglottic	29 T1 46 T2 9 T3	54 N0 11 N1 4 N2a 9 N2b 5 N2c 1 N3	67 cases (80%)	Positive in 8 cases (9.5%)

Table 1 (Continued)

Study	Perioperative complications	TCT (days)	ENS/GTM (days)	Hospital length of stay (days)	Adjuvant treatment	Local recurrence
Weinstein 2007 ³	No	-	-	3	-	ND
	No	-	-	8	-	
	No	-	-	5	CT + RT	
Alon 2012 ⁴	No	-	-	ND	-	No
	No	-	56		-	No
	Burning	4	38		-	No
	No	45	45		-	No
	No	Dependent	GTM RT		RT	No
	No	-	-		-	No
	No	-	GTM RT		RT	No
Ozer 2012 ¹⁰	1 conversion to negative margins	17 (1 case)	40 (1 case)	3.9 (mean)	RT (2 cases N+)	No (median of 6.8 months)
Ansarin 2013 ⁵	None in 10 cases	90%	70% (mean 12 days)	13 ± 6 days (mean)	70% (5 CT + RT; 1 new surgery for free margins; 1 RT)	No (median of 5 months)
Lallemant 2013 ⁸	No	4	5	ND	CT+RT	No
	No	-	2 years		RT	No
	No	-	21		-	No
	No	-	-		-	No
	No	-	20		CT+RT	No
	Bleeding	-	-		-	No
	No	-	2		RT	No
	No	-	8		-	No
	No	3	5		-	No
	No	3	4		-	No
Mendelsohn 2013 ⁹	None in 18 cases	None	0% GTM (ENS: ND)	11 (median)	10 CT+RT	No
Park 2013 ¹¹	None	Yes (all cases; mean 11.2 days)	Yes (all cases; mean 8.3 days)	13.5 (mean)	Yes in 8 cases (RT 3 cases, CT+RT 5 cases)	No (mean of 20.3 months)
Durmus 2014 ⁶	No	-	-	ND	-	ND
Kayhan 2014 ⁷	2 cases of aspiration pneumonia	1 case	Yes (all; mean 21.3 days)	Yes (all; mean 8 days)	5 CT + RT	(mean of 14.1 months)
Perez-Mitchel 2014 ¹²	No	3 (OTI)	14	5	-	No (median of 30 months)
Razafindranaly 2015 ¹	1 conversion 16 cases of bleeding 19 cases of aspiration pneumonia 1 pharyngocutaneous fistula	24 cases (24%; mean 8 days; 1 case dependent on TCT)	64 cases (76%; mean of 8 days; 1 case of permanent GTM)	15.1 (mean)	CT+RT in 43 cases (51%)	ND

-, procedure not performed; AEF, aryepiglottic fold; AT, arytenoid; BT, base of tongue; CT, chemotherapy; ENS, Enteral nutrition support?; E.P, epiglottis; GTM, gastrostomy; NDis, neck dissection; ND, no data; OTI, orotracheal intubation; PS, pyriform sinus; RT, radiotherapy; SL, sentinel lymph node screening; TCT, tracheostomy; VF, ventricular fold; VF, vocal fold

and “robotic surgery”]) was performed, and it retrieved 11 articles,^{1,3-12} totaling 176 cases, in addition to the patient reported herein (Table 1). It was observed that most of the included patients had tumors at an early stage (stages I and II) and that the surgery was performed with free margins in most cases, with few complications. The need for tracheostomy and a parenteral feeding tube was variable, but brief, in most cases. The need for adjuvant therapy was low and oncologic results showed no cases of local recurrence, demonstrating the safety of the method.

In this case, some aspects are noteworthy and were later verified by other studies summarized here: the patient had an uneventful postoperative period, in addition to very satisfactory oncologic and functional results. The desire to provide the patient’s late follow-up status led to the delay in reporting the present case.

Conclusion

This case describes the viability of supraglottic partial laryngectomy by transoral robotic approach, with good postoperative evolution and early rehabilitation. It is therefore a safe method, with very satisfactory oncologic and functional results.

Conflicts of interest

The authors declare no conflicts of interest.

References

1. Razafindranaly V, Lallemand B, Aubry K, Moriniere S, Vergez S, De Mones E, et al. Clinical outcomes with transoral robotic surgery for supraglottic squamous cell carcinoma: experience of a French evaluation cooperative subgroup of GETTEC. *Head Neck*. 2015; Suppl. 24:37–43.
2. Silver CE, Beitler JJ, Shaha AR, Rinaldo A, Ferlito A. Current trends in initial management of laryngeal cancer: the declining use of open surgery. *Eur Arch Otorhinolaryngol*. 2009;266:1333–52.
3. Weinstein GS, O’Malley BW Jr, Snyder W, Hockstein NG. Transoral robotic surgery: supraglottic partial laryngectomy. *Ann Otol Rhinol Laryngol*. 2007;116:19–23.
4. Alon EE, Kasperbauer JL, Olsen KD, Moore EJ. Feasibility of transoral robotic-assisted supraglottic laryngectomy. *Head Neck*. 2012;34:225–9.
5. Ansin M, Zorzi S, Massaro MA, Tagliabue M, Proh M, Giugliano G, et al. Transoral robotic surgery vs transoral laser microsurgery for resection of supraglottic cancer: a pilot surgery. *Int J Med Robot*. 2014;10:107–12.
6. Durmus K, Gokozan HN, Ozer E. Transoral robotic supraglottic laryngectomy: surgical considerations. *Head Neck*. 2015;37:125–6.
7. Kayhan FT, Kaya KH, Yilmazbayhan ED. Transoral robotic approach for schwannoma of the larynx. *J Craniofac Surg*. 2011;22:1000–2.
8. Lallemand B, Chambon G, Garrel R, Kacha S, Rupp D, Galy-Bernadot C, et al. Transoral robotic surgery for the treatment of T1-T2 carcinoma of the larynx: preliminary study. *Laryngoscope*. 2013;123:2485–90.
9. Mendelsohn AH, Remacle M, Van Der Vorst S, Bachy V, Lawson G. Outcomes following transoral robotic surgery: supraglottic laryngectomy. *Laryngoscope*. 2013;123:208–14.
10. Ozer E, Alvarez B, Kakarala K, Durmus K, Teknos TN, Carrau RL. Clinical outcomes of transoral robotic supraglottic laryngectomy. *Head Neck*. 2013;35:1158–61.
11. Park YM, Kim WS, Byeon HK, Lee SY, Kim SH. Surgical techniques and treatment outcomes of transoral robotic supraglottic partial laryngectomy. *Laryngoscope*. 2013;123:670–7.
12. Perez-Mitchell C, Acosta JA, Ferrer-Torres LE. Robotic-assisted salvage supraglottic laryngectomy. *P R Health Sci J*. 2014;33:88–90.