



ORIGINAL ARTICLE

## Effect of sugarcane biopolymer gel injected in rabbit vocal fold<sup>☆</sup>

Rodrigo Augusto de Souza Leão<sup>a,b,\*</sup>, Raquel Coelho de Assis<sup>c</sup>, Silvio da Silva Caldas Neto<sup>a,d</sup>, Mariana Montenegro de Melo Lira<sup>a,e,f</sup>, Silvio José de Vasconcelos<sup>d,b</sup>

<sup>a</sup> Universidade Federal de Pernambuco (UFPE), Recife, PE, Brazil

<sup>b</sup> Service in Otorhinolaryngology, Hospital Agamenom Magalhães, Recife, PE, Brazil

<sup>c</sup> Hospital Agamenon Magalhães, Recife, PE, Brazil

<sup>d</sup> Universidade de São Paulo (USP), São Paulo, SP, Brazil

<sup>e</sup> Universidade Estadual de Campinas (UNICAMP), Campinas, SP, Brazil

<sup>f</sup> Hospital das Clínicas, Universidade Federal de Pernambuco (UFPE), Recife, PE, Brazil

Received 8 March 2013; accepted 9 February 2014

### KEYWORDS

Vocal cords;  
Biopolymers;  
Larynx

### Abstract

**Introduction:** Alterations in the vocal folds that involve volume reduction and glottal closure failure result in exaggerated air escape during speech. For such situations, the use of implants or grafts of different materials has been proposed.

**Objective:** To define the effect of sugarcane biopolymer gel when implanted in the vocal folds of rabbits.

**Methods:** This was an experimental study. The vocal folds of rabbits injected with sugarcane biopolymer and saline solution were histologically evaluated after 21 and 90 days.

**Results:** Mild to moderate inflammation and increased volume were observed in all vocal folds injected with biopolymer, when compared to controls. There were no cases of necrosis or calcification.

**Discussion:** This study showed higher inflammatory reaction in cases than in controls and biopolymer biointegration to the vocal fold. This fibrogenic response with absence of epithelial repercussions suggests that the biopolymer in its gel form can be bioactive and preserve the normal vibratory function of the epithelium.

**Conclusion:** We show that in spite of producing an inflammatory reaction in vocal fold tissues, the material remained in vocal fold throughout the study period.

© 2014 Associação Brasileira de Otorrinolaringologia e Cirurgia Cérvico-Facial. Published by Elsevier Editora Ltda. All rights reserved.

### PALAVRAS-CHAVE

Pregas vocais;  
Biopolímeros;  
Laringe

### Comportamento do biopolímero da cana-de-açúcar em gel injetado em prega vocal de coelho

#### Resumo

**Introdução:** As alterações das pregas vocais que envolvem redução do seu volume e falha no fechamento glótico causam um escape exagerado de ar durante a fonação. Para essas situações, tem sido proposta a utilização de implantes ou enxertos de materiais diversos.

**Objetivo:** Definir o comportamento do biopolímero de cana-de-açúcar implantado nas pregas vocais de coelhos.

<sup>☆</sup>Please cite this article as: Leão RAS, Assis RC, Caldas Neto SS, Lira MMM, Vasconcelos SJ. Effect of sugarcane biopolymer gel injected in rabbit vocal fold. Braz J Otorhinolaryngol. 2014;80:220-5.

\* Corresponding author.

E-mail: rasl27@yahoo.com (R.A.S. Leão).

**Métodos:** Trata-se de um estudo experimental. Avaliaram-se histologicamente as pregas vocais de coelhos injetadas com biopolímero de cana-de-açúcar e solução fisiológica após 21 e 90 dias. **Resultados:** Foi observada a presença do biopolímero, reação inflamatória leve a moderada e aumento de volume em todas as pregas vocais injetadas em relação às de controle. Não houve casos de necrose ou calcificação.

**Discussão:** Este trabalho mostrou maior reação inflamatória nos casos que os controles além de biointegração do material na prega vocal. Essa resposta fibrogênica com ausência de repercussões epiteliais pode nos sugerir que o biopolímero em sua forma de gel pode ser bioativo e preservar as funções vibratórias normais do epitélio.

**Conclusão:** Neste trabalho, mostramos que apesar de produzir uma reação inflamatória nos tecidos das pregas vocais o material perdeu na prega vocal durante todo o período de estudo.

© 2014 Associação Brasileira de Otorrinolaringologia e Cirurgia Cérvico-Facial. Publicado por Elsevier Editora Ltda. Todos os direitos reservados.

## Introduction

When affected by congenital or acquired anomalies the vocal folds can upset glottal closure during phonation; in these circumstances the persistence of a glottal gap of variable size and shape of results in an exaggerated leak of exhaled air, which alters or prevents vocal fold vibration and alters the voice.<sup>1-4</sup> In these situations, the use of implants or grafts of different materials have been proposed to increase the affected vocal fold volume and thus improve glottal coaptation during phonation.<sup>5</sup>

The choice and use of the ideal material depends on several factors, such whether it is easy to obtain, quantity available, low donor morbidity, immunogenic and mutagenic characteristics, susceptibility to infection, malleability, absorption rate and cost.<sup>6</sup>

Currently there is a growing interest in the production through fermentation processes, as well as the scientific and clinical use of polysaccharides obtained by using microorganisms capable of converting certain substances into gels, viscous solutions or membranes (biopolymers).<sup>7</sup>

An exopolysaccharide biopolymer obtained by fermentation of sugarcane molasses by a bacterium (*Zoogloea* SP) was synthesized after 1990.<sup>8</sup> Its low cytotoxicity, biocompatibility and low production cost stimulated research on this material.<sup>9</sup> Its use has been widely studied in several research projects in the reconstruction of different tissues of the human body.<sup>9-15</sup>

No study had yet been performed to evaluate the possibility of using sugarcane biopolymer (SCB) as graft material in the vocal folds.

## Objectives

This study aimed to analyze tissue reaction 21 and 90 days after SCB injection in the vocal folds of rabbits, describing the presence of the material and the inflammatory process, as well as vocal cord thickness.

## Methods

This is a prospective randomized case-control experimental study.

A total of 12 adult male California rabbits, ranging in weight from 1.80 kg to 3.7 kg, with good nutritional

status and median weight of 2.45 kg were selected. The rabbit was chosen because the vocal folds of rabbits are similar to human vocal folds. The vivisection of the animals complied with the requirements of Federal Law No. 9605 art. 32 and Decree No. 3179 art. 17 dated from 09/21/1999. The Ethics Committee on Animal Experimentation of the institution recommended full approval, under number 23076.003670/2009-46.

Surgical procedures were performed under general anesthesia without tracheal intubation with laryngeal exposure of rabbits by oral route under direct view. One vocal fold received an injection of 0.1 mL of SCB in gel form (1% polysaccharide hydrogel). The contralateral vocal fold was submitted to the same procedure with 0.1 mL of saline solution. There was no technical difficulty in performing the procedures in rabbits.

For the histological analysis, the larynx was excised and divided into two hemi-larynges. The animals were divided into two temporal groups, each with five rabbits, randomly selected. Group definition was carried out by drawing lots after the surgical procedure. The first group was euthanized 21 days after the procedure (group I) and the second after 90 days (group II).

The rabbits were euthanized with an overdose of the anesthetic drugs xylazine and ketamine.

The choice of the vocal fold to be submitted to SCB implantation was randomly assigned before the surgery. The biopolymer was inserted between the vocal muscle and laryngeal cartilage (Fig. 1). The vocal fold submitted to saline



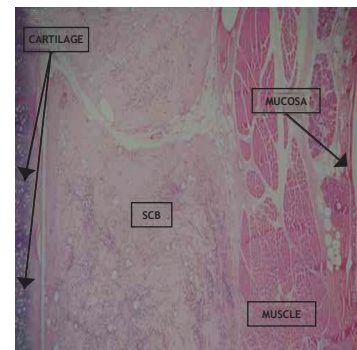

**Figure 1** Photomicroscopy of rabbit right vocal fold 3 weeks after SCB implantation. Note the biopolymer deposits among the skeletal muscle fibers, with no mucosal alterations. (HE staining, 40×)

solution injection only was considered the control vocal fold. Two animals died; the first in the immediate postoperative period and the second during surgery, probably due to deep anesthesia. Neither of these animals was used in the study.

The two hemi-larynges were evaluated by a single examiner, blinded to the group to which they belonged. The surgical specimens were fixed in 10% formalin for 24 hours and three-micrometers thick coronal sections were performed, going through the membranous portion of the vocal fold. The sections were stained with hematoxylin-eosin (HE).

The inflammatory process intensity in the vocal fold submitted to biopolymer injection was compared to the contralateral vocal fold in the different study periods: 21 days (group I) and 90 days (group II) after the procedure.

A comparative study was performed for the presence of fibrosis, lymphocytic inflammatory infiltrate, polymorphonuclear infiltrate, giant cell predominance, cell types (neutrophils, mast cells, lymphocytes, plasma cells, eosinophils, and histiocytes), presence of biopolymers, calcification, necrosis and angiogenesis and thickness measurements in its greatest width in the vocal fold with SCB in relation to the control fold in both study periods.

The histological variables used for lymphomononuclear inflammatory infiltrate were absent (0), grade I (< 10% of the area occupied by inflammatory cells), grade II (11%-50%), grade III (> 50%). For polymorphonuclear inflammatory infiltrate: absent (0), grade I (< 10% of the area occupied by inflammatory cells), grade II (11%-50%) and grade III (> 50%). For giant cells, the mean number of giant cells per high-power field was used (magnification  $\times 40$ ).

Qualitative variables for fibrosis were: score 0 (absent), score 1 (mild, rare fibers in up to 10% of the area) score 2

(moderate, dispersed fibers, young, not modeled, between 10% and 75%) and score 3 (intense, mature fibers, modeled, 75% to 100%). Biopolymer persistence was present or absent; calcification (present or absent), necrosis (present or absent); angiogenesis was evaluated for the mean number of vascular spaces per high-power field (magnification  $\times 40$ ).

Vocal fold thickness was measured from the point of greatest width of the vocal fold from the cartilage to the epithelial surface, using a ruler overlapping the lamina.

To compare the qualitative variables (intensity of the infiltrate, cell predominance, fibrosis) between the groups, Fisher exact test was used, which tests the homogeneity of the two groups in relation to data distribution of responses at the different valuated levels. To compare the quantitative variables (angiogenesis, giant cells and vocal fold thickness), the Mann-Whitney U-Wilcoxon test was used, which is a nonparametric test for the evaluation of two independent populations when one cannot classify the sample as having normal distribution.

## Results

Tables 1 and 2 show the findings of Group I (21 days). Tables 3 and 4 show the findings in group II (90 days).

All rabbits showed the presence of SCB. No specimen exhibited rejection of the material, necrosis or calcification. The vocal folds injected with saline solution showed no inflammatory reaction in both groups. In rabbits number 2, 3, 4 and 7, the presence of polymorphonuclear inflammatory infiltrate consisted predominantly of eosinophils.

**Table 1** Histological characteristics found in Group I - 21 days - Vocal fold with biopolymer.

Rabbit	Thickness	Polymer	LMNII	PMNII	GC	Fibrosis	Angiogenesis
1	2.2	+	1	0	13.4	1	1,5
2	3.1	+	2	Eos 1	1.7	0	3,9
4	4.0	+	2	Eos 3	2.6	1	3,7
5	4.0	+	1	0	13.6	1	3,4
10	2.2	+	1	0	64.0	0	2,0

LMNII, lymphomononuclear inflammatory infiltrate (0-3); PMNII, polymorphonuclear inflammatory infiltrate (0-3), Eos, cellular predominance of eosinophils, GC (giant cells), mean number of giant cells per high-power field (40  $\times$ ); Fibrosis, intensity of fibrosis observed; Polymer, presence or absence of the biopolymer; Angiogenesis, mean number of vascular spaces per high-power field (40  $\times$ ); thickness, measurement of the vocal fold thickness at its point of greatest width.

**Table 2** Histological characteristics found in Group I - 21 days - Control vocal fold.

Rabbit	Thickness	Polymer	LMNII	PMNII	GC	Fibrosis	Angiogenesis
1	1.8	0	0	0	0	0	0
2	1.1	0	0	0	0	0	0
4	2.4	0	0	0	0	0	0
5	2.4	0	0	0	0	0	0
10	2.4	0	0	0	0	0	0

LMNII, lymphomononuclear inflammatory infiltrate (0-3); PMNII, polymorphonuclear inflammatory infiltrate (0-3), Eos, cellular predominance of eosinophils, GC (giant cells), mean number of giant cells per high-power field (40  $\times$ ); Fibrosis, intensity of fibrosis observed; Polymer, presence or absence of the biopolymer; Angiogenesis, mean number of vascular spaces per high-power field (40  $\times$ ); thickness, measurement of the vocal fold thickness at its point of greatest width.

**Table 3** Histological characteristics found in Group II - 90 days - Vocal fold with biopolymer.

Rabbit	Thickness	Polymer	LMNII	PMNII	GC	Fibrosis	Angiogenesis
3	1.3	+	2	Eos 1	0.7	2	5.6
7	2.9	+	1	Eos 1	0.6	2	1.7
9	5.0	+	1	0	32.0	2	3.7
11	2.8	+	1	0	6.2	1	6.3
12	3.0	+	1	0	27.0	1	5.9

LMNII, lymphomononuclear inflammatory infiltrate (0-3); PMNII, polymorphonuclear inflammatory infiltrate (0-3), Eos, cellular predominance of eosinophils, GC (giant cells), mean number of giant cells per high-power field (40 ×); Fibrosis, intensity of fibrosis observed; Polymer, presence or absence of the biopolymer; Angiogenesis, mean number of vascular spaces per high-power field (40 ×); thickness, measurement of the vocal fold thickness at its point of greatest width.

**Table 4** Histological characteristics found in Group II - 90 days - Control vocal fold.

Rabbit	Thickness	Polymer	LMNII	PMNII	GC	Fibrosis	Angiogenesis
3	1.2	0	0	0	0	0	0
7	2.0	0	0	0	0	0	0
9	1.9	0	0	0	0	0	0
11	1.4	0	0	0	0	0	0
12	1.2	0	0	0	0	0	0

LMNII, lymphomononuclear inflammatory infiltrate (0-3); PMNII, polymorphonuclear inflammatory infiltrate (0-3), Eos, cellular predominance of eosinophils, GC (giant cells), mean number of giant cells per high-power field (40 ×); Fibrosis, intensity of fibrosis observed; Polymer, presence or absence of the biopolymer; Angiogenesis, mean number of vascular spaces per high-power field (40 ×); thickness, measurement of the vocal fold thickness at its point of greatest width.

When comparing group I (21 days) and group II (90 days) regarding the presence of fibrosis in the vocal folds with biopolymer, lymphomononuclear inflammatory infiltrate, polymorphonuclear inflammatory infiltrate and the analysis between the predominance of giant cells and angiogenesis between the biopolymer injection groups, there was no statistically significant difference between groups.

Regarding differences in thickness between the implanted and control vocal folds, the difference was statistically significant, as shown in Table 5.

**Table 5** Comparative analysis of thickness, measured at its greatest width in millimeters, of rabbit vocal folds injected with sugarcane biopolymer and control vocal folds.

Rabbit (n)	SCB / Thickness (mm)	Control/ Thickness (mm)	
1	2.2	1.3	
2	3.1	2.9	
4	4.0	5.0	
5	4.0	2.8	
10	2.2	3.0	
3	1.3	1.2	p =
7	2.9	2.0	0.0058
9	5.0	1.9	
11	2.8	1.4	
12	3.0	1.2	

Group I, 21 days and Group II, 90 days. Significant for comparison. (Mann-Whitney U, Wilcoxon Test).

There were no epithelial layer lesions in the vocal folds evaluated by microscopy, as shown in Fig. 2.



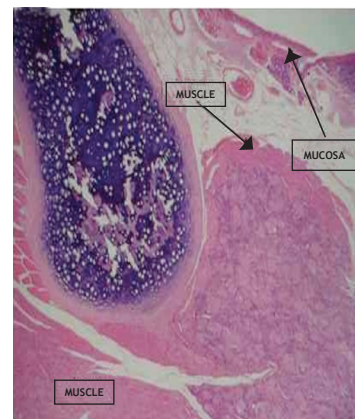

**Figure 2** Photomicroscopy of rabbit right vocal fold 3 months after SCB implantation. Note the biopolymer deposits between the vocal muscle fibers, with no mucosal alterations. (HE staining, 40×)

### Discussion

Vocal fold alterations that involve a reduction of volume and failure of glottal closure result in an exaggerated air escape during speech, which makes the voice excessively breathy.

For some of these cases, surgical procedures resulting in an increase of the affected vocal fold volume to reduce the



glottal gap may be indicated. However, placing a material inside the fold can alter its vibrational properties, either by the presence of the material itself, or by the inflammatory changes it will produce in the subepithelial space, resulting in voice hoarseness.

To date, there has been no consensus in the literature regarding the type of material to be used in vocal folds. Several materials have been tested, including fat, which seems to be the most used in Brazil, mainly due to its prompt availability and low cost and that can be inserted through a submucosal pouch in the vocal fold under general anesthesia.<sup>10</sup>

Others, such as hydroxyapatite have had positive literature references but are expensive. One of the advantages of injectable substances is that they can be applied without the need for general anesthesia, but this is not the case for hydroxyapatite, fascia and areolar tissue, which need to be introduced after the creation of a submucosal pouch in the vocal fold.<sup>5,6,11,16-18</sup>

The sugarcane biopolymer has been the subject of numerous studies. Several studies have assessed its properties in different systems, such as the restoration of vascular and abdominal walls, as well as the middle ear inflammatory response.<sup>9-15</sup>

The use of the SCB gel on the vocal folds has never been described. This material was chosen because it is injectable and meets certain criteria, such as the fact that it is easy to handle, its biocompatibility, low cost and low probability of infection, which makes it a good candidate for correction of pathological vocal fold alterations.<sup>6,18</sup>

In our study, we found a mild to moderate inflammatory response in both temporal groups of vocal folds with SCB. There was no significant inflammatory reaction caused by the surgical procedure in the control vocal folds. Other substances studied in the literature showed similar results in relation to the inflammatory response between the cases and their controls. Duprat, in 2001<sup>5</sup> studied the behavior of fat grafts in rabbits and obtained similar inflammatory responses between cases and controls. The author states that the fat did not appear to interfere with the inflammatory response in the surgical wound of the control vocal fold. However, the surgery performed by this author is different than what we did. He created a pouch to receive the fat graft in the vocal fold and the control was the similar surgical trauma without graft placement. Autologous fat obviously has a lower cost than the SCB.<sup>18</sup>

The trauma of saline solution injection was not sufficient to trigger inflammatory activity or a fibrogenic responses in our observations and in the literature using a similar methodology. In 2007, Perazzo et al.<sup>19</sup> used a surgical technique similar to ours to inject hyaluronic acid in vocal folds of rabbits. This author obtained similar results to those of our study in control vocal folds, in which the injection of saline solution was used. We observed virtually no inflammatory response in the vocal folds injected with saline solution. Hyaluronic acid, as well as the SCB, can be injected under local anesthesia in humans, but it has a higher cost.

The use of SCB in gel form resulted in greater inflammatory responses than their controls and this inflammatory activity persisted throughout the study period. The 3-week and 3-month cases were statistically equivalent for all inflammatory variables studied. The inflammatory response basically consisted of lymphomononuclear infiltrate of mild

to moderate intensity and some rabbits showed polymorphonuclear infiltrate with eosinophil predominance.

This finding was not described in other studies performed with other substances. There has been no description of the presence of eosinophils in literature with SCB use elsewhere. These cells are responsible for allergic reactions and their presence should be further studied, as the possibility of contaminating substances such as dust used in surgical gloves may have contributed to their appearance, as well as the fact that the infiltration site or gel formulation may be related to this finding.

The gel SCB-induced fibrogenesis was mild to moderate in intensity. The observed pattern showed a peripheral predominance with apparent formation of fibrous capsules. Some specimens, such as rabbit 2 vocal fold, with SCB, showed a nodular and non-homogeneous pattern. Even in cases where the biopolymer location was more superficial, there was no alterations in the epithelial layer or Reinke space. As reported in the works of Flinck C,<sup>20</sup> Thibeault SL<sup>21,22</sup> and Longaker MT<sup>23</sup> the preservation of the subepithelial layers is extremely important to preserve the mucosal wave and voice quality.

This fibrogenic response with absence of epithelial repercussions - no retractions, no pus formation or extrusion - suggests that the gel biopolymer can be bioactive and preserve normal epithelial vibratory function. However, the presence of an inflammatory process in the subepithelial layers may suggest a change in the physical properties of Reinke space, which also has major importance in voice production. Any reduction in the amplitude of the mucosal wave can cause voice hoarseness. However, this inflammatory response also occurred with all the other materials studied before.

Although there are foreign body giant cells, we observed elements that suggested good integration of the biopolymer with tissues, such as the constant presence of angiogenesis and fibrous cords that passed through the biopolymer. Because of the SCB bio-integration, with cells invading its intimacy, it was not possible to easily identify in the studied slides the precise limits of the material within the vocal fold and sometimes the biopolymer seemed to be disseminated into the tissue, which prevented the measurement of total area occupied by the SCB. For this reason, a more detailed analysis of the degree of biopolymer absorption has not been possible. However, since it was more difficult to determine the biopolymer region in the 3-month group, there may be some biopolymer absorption over time, even if it was partial.

On the other hand, we analyzed vocal fold thickness in its greatest cross-sectional dimension with the purpose of assessing the increase in volume. The larynges were not sectioned according to a standard in all rabbits, and so the comparison between temporal groups (21 days and 90 days) would have a significant bias. However, as the vocal cords of the each larynx were sectioned in the same way, it was possible to compare the thickness of those that received SCB with the control ones.

The vocal fold increase was significant and this is extremely important, as one of the main objectives of biomaterial injection in the vocal folds is precisely to increase its volume and the consequent glottal closure, allowing improved vocal production.

In contrast to what occurred in cases that received other substances, there were no cases of biopolymer rejection or

complete absorption in the present study. The SCB remained present in all the injected vocal folds. During the macroscopic analysis, the vocal fold with SCB was sometimes easily identified by the difference in volume caused by the presence of the biopolymer (Fig. 3).



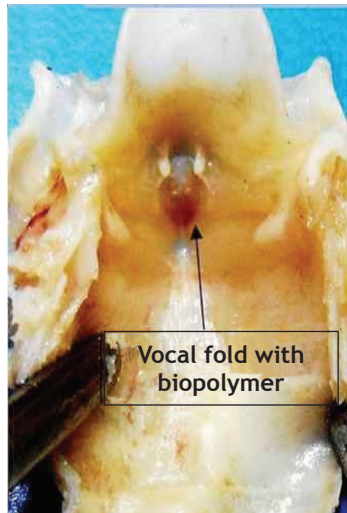

**Figure 3** Photograph of rabbit larynx after 3 weeks of SCB implantation in the right vocal fold. Macroscopically, we observe the deletion of the groove between the vocal fold and the ipsilateral ventricular band.

## Conclusion

Despite causing an inflammatory reaction in vocal fold tissues that persisted throughout the study period, injected SCB remained in the vocal fold after three months considerably increasing vocal fold volume for up to 90 days in .

## Conflicts of interest

The authors declare no conflicts of interest.

## References

- Gimenez LM, Zafra H. Vocal Cord Dysfunction: Anupdate. *Ann Allergy Asthma Immunol.* 2011;106:267-74.
- Kenn K, Balkissoon R. Vocal cord dysfunction: what do we know? *Eur Respir J.* 2011;37:194-200.
- Morris MJ, Christopher KL. Diagnostic criteria for the classification of vocal cord dysfunction. *Chest.* 2010;138:1213-23.
- Allen J Cause of vocal fold scar. *Curr Opin Otolaryngol Head Neck Surg.* 2010;18:475-80.
- Duprat A, Costa H, Eckley C, Pupo D, Rossi H. Implante de gordura no espaço de Reinke para a correção de alterações histoestruturais das pregas vocais. *Braz J Otorrinolaryngol.* 2001;67:78-83.
- Constantino P, Friedman, C. Soft tissue augmentation and replacement in head and neck general consideration. *Otolaryngol Clin North Am.* 1994;27:1-12.
- Berwanger AL, Scamparini AR, Domingues NM, Vanzo LT, Treichel H, Padilha FF. Produção de biopolímero sintetizado por *Sphingomonas capsulata* a partir de meios industriais. *Ciênc Agrotec.* 2007;31:177-83.
- Melo FAD. Contribuição ao Estudo Cinético da Produção de Polissacarídeo Extracelulares por Zoogloeasp em Melão de Cana-de-Açúcar [tese]. Recife: Universidade Federal de Pernambuco; 2003.
- Castro CMMB, Aguiar JLA, Melo FAD, Silva WTF, Marques E, Silva DB. Citotoxicidade de biopolímero de cana-de-açúcar. *Fac Med Univ Fed Pernamb.* 2004;49:119-23.
- Sato K, Umeno H, Nakashima T. Histological investigation of liposuctioned fat for injection laryngoplasty. *Am J Otolaryngol.* 2005;26:219-25.
- Coelho MCO, Carrazoni PG, Monteiro VLC, Melo FAD, Mota RA, Tenório Filho F. Biopolímero produzido a partir da cana de açúcar para a cicatrização cutânea. *Acta Bras Cir.* 2001;17:11-3.
- Vilar FO, Vasconcelos GB, Lima RFB, Lima SVC, Aguiar JL. Um novo material para tratamento da incontinência urinária: estudo em ratos. *Acta Bras Cir.* 2005;20:13-9.
- Aguiar JL, Lins EM, Marques SRB, Barros Coelho AR, Rossiter RO, Melo RJV. Sugarcane biopolymer patch in femoral arteryangioplasty on dogs. *Acta Bras Cir.* 2007;22:77-81.
- Silva DB, Aguiar JL, Marques A, Coelho ARB, Rolim Folho EL. Miringoplastia com enxerto livre de membrana de biopolímero de cana de açúcar e fásia autóloga em *Chinchillalangier*. *An Fac Med Univ Fed Pernamb.* 2006;51:45-51.
- Mayer DBL, Araújo J, Leal M, Caldas Neto S. Sugarcane biopolymermembrane: experimental evaluation in the middle ear. *Braz J Otorhinolaryngol.* 2011;77:44-50.
- Brandenburg J, Kikhan W, Koshkee D. Vocal cord augmentation with autogenous fat. *Laryngoscope.* 1992;102:468-95.
- Shindo M, Zaretsky L, Rice D. Autologous fat injection for unilateral vocal fold paralysis. *Ann Otol Rhinol Laryngol.* 1996;105:602-6.
- Duprat A. Comportamento histológico do enxerto autólogo de gordura na prega vocal de coelho [tese]. São Paulo: Faculdade de Ciências Médicas da Santa Casa de São Paulo; 2001.
- Perazzo PL, Duprat A, Lancelotti C, Donati F. Estudo preliminar do comportamento histológico da prega vocal do coelho após injeção de ácido hialurônico. *Braz J Otorrinolaryngol.* 2007;73:171-8.
- Flinck C. Structure cordaleet pathologies vocals. *Rev Laryngol Otol Rhinol.* 2005;126:195-300.
- Thibeault SL, Rousseau B, Welham NV, Hirano S, Bless DM. Hyaluronan levels in acute vocal cord scar. *Laryngoscope.* 2004;114:760-4
- Thibeault SL, Bless DM, Gray SD. Interstitial protein alterations in rabbit vocal folds with scar. *J Voice.* 2003;17:377-83
- Longaker MT, Chiu ES, Adzick NS, Stern M, Harrison MR, Stern R. Studies in fetal wound healing. *Ann Surg.* 1991;213:292-6.