

# Immunodetection of *Helicobacter* sp. and the associated expression of ABO blood group antigens in the gastric mucosa of captive and free-living New World primates in the Amazon Region

Délia Cristina Figueira Aguiar<sup>1/+</sup>, Vera Lúcia de Souza Barros<sup>1,2</sup>, Washington Luiz Assunção Pereira<sup>3</sup>, Rosane do Socorro Pompeu de Loiola<sup>4</sup>, Gyselly Cássia Bastos de Matos<sup>2</sup>, João Valsecchi<sup>5</sup>, Tereza Cristina Oliveira Corvelo<sup>6</sup>

<sup>1</sup>Faculdade de Medicina Veterinária <sup>2</sup>Instituto de Ciências Biológicas, Universidade Federal do Pará, Belém, PA <sup>3</sup>Seção de Patologia, Instituto Evandro Chagas, Ananindeua, PA, Brasil <sup>4</sup>Instituto de Saúde e Produção Animal, Universidade Federal Rural da Amazônia, Belém, PA, Brasil <sup>5</sup>Seção de Microbiologia, Laboratório Central do Estado, Belém, PA, Brasil <sup>6</sup>Diretoria Técnico Científica, Instituto de Desenvolvimento Sustentável Mamirauá, Tefé, AM, Brasil

*The histo-blood group ABH antigens were first described in humans. These antigens are only present on erythrocytes from great apes and humans, while in more primitive animals they are found in tissues and body fluids. The ABH antigens are mainly distributed in tissues exposed to the external environment and potentially serve as ligands for pathogens or inhibitors of tissue connections. The objective of this paper was two-fold: (i) to determine the presence of Helicobacter sp. in the gastric mucosa of 16 captive and 24 free-living New World monkeys and (ii) to evaluate the presence of histopathological alterations related to bacterial infection and the associated expression of ABH antigens in the tissue. Stomach tissues from 13 species of monkey were assessed using haematoxylin-eosin and modified Gram staining (Hucker) methods. An immunohistochemical analysis of the tissue revealed the presence of infectious bacteria that were characteristic of the genus Helicobacter sp. The results demonstrate that various species of monkey might be naturally infected with the Helicobacter sp. and that there is an increased susceptibility to infection. This study serves as a comparative analysis of infection between human and non-human primates and indicates the presence of a new species of Helicobacter.*

Key words: New World primates - *Helicobacter* sp. - ABO blood group system - immunohistochemistry

*Helicobacter* are helicoidal, flagellated, Gram-negative and microaerophilic bacteria that include a large number of species isolated from the gastrointestinal tracts of humans and other animal species, such as Old and New World primates (Dubois et al. 1994, Lundström et al. 2001, Tamashiro et al. 2005).

Baskerville and Newell (1988) have described the clinical association of chronic gastritis due to the natural infection of Old World primates (*Macaca mulatta*) by the bacterial species *Helicobacter pylori*. Other studies have described how rhesus monkeys also develop gastric pathologies, such as peptic ulcers and even stomach cancer, when infected by *H. pylori* (Dubois et al. 1991, 1994, 1999). Therefore, these animals have been used as models for comparative studies with humans. The induced infection of the New World *Saimiri* sp. resulted in a slight and temporary inflammation of the mucosa in a great majority of animals (Stadtländer et al. 1998). Thus, the results from studies focused on understanding *Helicobacter* spp infections and associated diseases in various hosts might help to increase our understanding of pathogenic mechanisms (Atherton 2005).

A new species of *Helicobacter* was isolated and associated with chronic colitis in the New World monkey species *Saguinus oedipus* (Saunders et al. 1999). In 2005, Mello et al. (2005) described the presence of these bacteria in the gastric environment of marmosets (*Callithrix jacchus*) and suggested that a natural bacterial colonisation could occur among these primates. More recently, a new species of *Helicobacter* (*Helicobacter callitrichis*) was isolated from *C. jacchus* (Tamashiro et al. 2005).

Additionally, polymorphism in the ABO blood groups of humans and other primates, determined by the expression of the A, B or H(O) antigens, is made up of fucosylated and terminal oligosaccharides linked to proteins and lipids, whose main function responsible for and capable of promoting their conservation throughout evolution still remains unknown (Fox et al. 2008). These antigens are distributed in tissues and are primarily localised in epithelial cells that function as a barrier to the external environment; hence, it is believed that these antigens could either serve as ligands to specific pathogens or inhibit pathogenic interactions at the cell surface (Henry 2001).

The direct interactions of *H. pylori* with ABH antigen structures initially demonstrated that individuals expressing fucosylated antigens (H and Lewis b) were more susceptible to disease because the microorganism utilises these epitopes to adhere to host cells (Borén et al. 1993). The presence of such receptors has been investigated in the gastric mucins of rhesus monkeys (Lindén et al. 2004) and the results are consistent with previous evidence.

Financial support: FINEP, UFPA, IEC, CENP

+ Corresponding author: delia@ufpa.br

Received 21 March 2011

Accepted 13 September 2011

Studies in human adults and children in Brazil (Martins et al. 2006, Rodrigues et al. 2007) and other countries (Brigić et al. 2002, Kanbay et al. 2005) indicate an association of ABO blood types with *H. pylori* infection. Individuals with O and Lewis b phenotypes demonstrated an increased susceptibility to infection and colonisation, which resulted in the development of gastric pathologies.

Therefore, it is important to understand the epidemiology and zoonotic potential of helicobacteriosis and to identify new *Helicobacter* spp from non-human primates because their susceptibility to many species-specific pathogens is similar to humans and, thus, they serve as valuable models for studying human infectious diseases (Bennett et al. 1998, Tamashiro et al. 2005).

In this study, we identified the presence of *Helicobacter* sp. in different species of captive and free-living New World primates and examined the occurrence of histopathological changes related to this infection. Moreover, we examined the expression of these antigens in the gastric mucosa as markers for genetic predisposition to bacterial infection.

## MATERIALS AND METHODS

**Animals** - Wild monkeys were obtained from the following distinct geographical areas in the Amazon Region, Brazil: Amazon National Park, a municipality of Itaituba located in the southwestern area of the state of Pará (PA), Mamirauá Sustainable Development Reserve, state of Amazonas (AM), located in the middle of the Solimões River region, Amanã Sustainable Development Reserve, Central Amazon, AM, located in the lower Rio Negro region, and forest areas in the municipality of Juriti, PA. The captive animals were obtained from the National Centre of Primates (CENP) located in the city of Ananindeua, PA (Table I).

A total of 16 samples of gastric tissue were obtained from captive monkeys that died at different time periods throughout the duration of the study. These animals did not present a history of stomach disease and were fed a balanced diet of fresh fruit, roots, insects and other items in accordance with the natural diet for each species. Some of the samples were obtained from the CENP collection (2004-2005), while others came from autopsies conducted during the study period (2005-2007). The organs from 24 free-living wild monkeys were obtained through donations from other projects in different geographic areas of the Amazon.

**Histopathological diagnosis and detection of the genus *Helicobacter*** - All of the specimens analysed were obtained from the antral region of the stomach. The gastric tissue from the primate species was collected in buffered formalin and processed in paraffin. Subsequently, 4-5 µm tissue slices were mounted onto silanised slides for use in histopathological, modified Gram staining (Hucker 1921) and immunohistochemical analyses.

Slides containing the gastric tissue from each animal were stained using the haematoxylin-eosin method for the histopathological diagnosis of gastric tissue and modified Gram staining (Hucker 1921) was used to detect *Helicobacter*-type HLO. These analyses were per-

formed using conventional optical microscopy. The bacteria were characterised by their bacillary (curved and spiralled) and coccoid characteristics.

**Immunohistochemistry for detecting *H. pylori*** - The tissue were deparaffinised in xylene, rehydrated in methanol dilutions and washed with phosphate buffer (pH 7.6) followed by antigenic exposure in a citrate buffer (pH 6.0) heated for 15 min in a microwave. The tissues were pre-incubated in blocking buffer [phosphate buffered saline (PBS) and bovine albumin at a 1:20 dilution] for 10 min and subsequently incubated with anti-*H. pylori* antibody (polyclonal rabbit anti-*H. pylori*; DAKO, Denmark B0471) for 1 h at a dilution of 1:100 in blocking buffer (Haqqani 2001). After the primary antibody incubation, the slides were again washed and blocked in blocking buffer. The secondary antibody (polyclonal swine anti-rabbit AP; DAKO D0306) was added at a dilution of 1:80 and the slides were incubated for 1 h. After a final wash with PBS, the staining was visualised with HistoMark RED activating solution (KLP Laboratories, Maryland USA; 556900). The gastric tissue slices were additionally stained with haematoxylin. As a positive control, a sample of human *H. pylori* gastric tissue was used. For the negative controls, the primary antibody was replaced with blocking buffer.

**Immunohistochemistry for detecting ABH antigen expression** - To determine whether the A, B and H antigens were expressed in the primate organs, a modified

TABLE I  
Primate species and origin analysed in this study

Specie	n	Origin (identification of the animal)
<i>Alouatta nigerrima</i>	1	PARNA (An)
<i>Aotus infulatus</i>	2	CENP (Ai <sub>1</sub> , Ai <sub>2</sub> )
<i>Cacajao melanocephalus</i>	2	RDSA (Cm <sub>1</sub> , Cm <sub>2</sub> )
<i>Callicebus hoffmanni</i>	2	PARNA (Ch <sub>1</sub> -Ch <sub>2</sub> )
<i>Callithrix jacchus</i>	5	CENP (Cj <sub>1</sub> -Cj <sub>5</sub> )
<i>Cebus albifrons</i>	2	PARNA (Cal <sub>1</sub> , Cal <sub>2</sub> )
<i>Cebus apella</i>	9	CENP (Cap <sub>1</sub> -Cap <sub>4</sub> ); JTR (Cap <sub>5</sub> ); PARNA (Cap <sub>6</sub> -Cap <sub>9</sub> )
<i>Mico humeralifer</i>	1	PARNA (Mh)
<i>Pithecia irrorata</i>	2	PARNA (Pi <sub>1</sub> , Pi <sub>2</sub> )
<i>Saguinus fuscicollis</i>	1	CENP (Sf)
<i>Saguinus inustus</i>	3	RDSA (Si <sub>1</sub> -Si <sub>3</sub> )
<i>Saimiri sciureus</i>	8	CENP (Ss <sub>1</sub> a Ss <sub>4</sub> ); JTR (Ss <sub>5</sub> -Ss <sub>8</sub> )
<i>Saimiri vanzolinii</i>	2	RDSM (Sv <sub>1</sub> , Sv <sub>2</sub> )
Total	40	-

CENP: National Centre of Primates; JTR: municipality of Juriti, state of Pará; PARNA: Amazon National Park; RDSA: Amanã Sustainable Development Reserve; RDSM: Mamirauá Sustainable Development Reserve.

indirect immunoperoxidase technique was used (Pedal et al. 1989, Martins et al. 2006). Antibodies produced commercially for the detection of human antigens were employed. To detect the H antigen, *Ulex europaeus* lectin (Sigma, Switzerland - UEA I) was utilised. The tissue slices were processed, mounted onto histological slides, deparaffinised in xylene and then treated with methanol containing 0.3% H<sub>2</sub>O<sub>2</sub>. Subsequently, the sections were washed in phosphate buffer (pH 7.6) and blocked in blocking solution (PBS and bovine albumin), followed by a 1-h incubation with anti-A and anti-B monoclonal antibodies (Fresenius Hemocare Brasil) at a 1:10 dilution and peroxidase-conjugated *U. europaeus* lectin (Sigma) diluted 1:50 in blocking buffer at room temperature. All of the slides were washed with phosphate buffer and the slides that were incubated with anti-A and anti-B antibodies were treated with blocking solution followed by a second incubation with peroxidase-conjugated anti-mouse IgM ( $\mu$ -chain specific - Sigma) for 1 h. After washing in phosphate buffer, the slides were developed in Tris buffer containing diaminobenzidine and hydrogen peroxide. The slides were subsequently stained with haematoxylin, dehydrated and mounted with Entellam (Sigma).

Because all primates are secretors of ABH substances (Apoil et al. 2000), the characterisation of the blood groups was based on the expression of the individual antigens in the stomach epithelium and mucus. This classification method was previously established in another study (Ito et al. 1990) because saliva or other secretions from the animal were not available.

Non-parametric statistical tests (i.e., G-test, Kappa, Fisher tests, among others) were conducted to detect differences between the variations investigated using the computing program BioEstat 5.0 (Ayres et al. 2007). Statistical significance was accepted at the 95% confidence internal level ( $p$  value < 0.05).

**Ethics** - The protocol for the collection and sampling of wild and captive animals was approved by the Federal Environmental Agency (IBAMA 086/2004, 0013/2004 and 001/2008) and the Ethics in Research Committee at the Evandro Chagas Institute (069-2005) Belém, PA, Brazil.

## RESULTS

**Detection of *Helicobacter*-type HLO using modified Gram staining** - Of the 40 samples of monkeys analysed in this study using the modified Gram staining method, 19 were considered positive for the presence of HLO, eight being from the captive animals and 11 from free-living monkeys.

Among the positive captive primates, three samples were from the species *Cebus apella*, one from *Saimiri sciureus*, three from *C. jacchus* and one from *Aotus infulatus*.

In the free-living group of monkeys, three samples were from *S. sciureus*, two from *C. apella*, one from *Cacajao melanocephalus*, one from *Saguinus inustus*, one from *Saimiri vanzolinii*, one from *Mico humeralifer*, one from *Pithecia irrorata* and one from *Callicebus hoffmanni*.

The binomial test revealed that the proportion of animals that were Gram-positive for HLO did not differ between the free-living and captive animals ( $p_{bi} = 0.7960$ ).

**Immunohistochemical detection of *H. pylori*** - When the samples were tested using immunohistochemistry for the specific detection of *H. pylori*, 12 positive samples were found; five samples were from the CENP and seven were from the wild animals group (Figure).

The five CENP animals that were positive for *H. pylori* belonged to the species *A. infulatus*, *C. apella*, *C. jacchus*, *S. sciureus* and *Saguinus fuscicollis*; the last two species were negative for *H. pylori* in the modified Gram staining analysis. The wild primates were from the species *S. vanzolinii*, *C. melanocephalus*, *S. inustus*, *C. apella*, *M. humeralifer*, *P. irrorata* and *C. hoffmanni*.

A comparison of the different diagnostic methods used in this study (Table II) indicated that there was significant consistency between the modified Gram staining and immunohistochemical techniques in detecting the *Helicobacter* sp. Notably, the immunohistochemical analysis detects specific epitopes of the bacteria, while the modified Gram staining technique only detects HLO. These analyses were performed using bacteria that were characterised according to their bacillary (curved and spiral) and coccoid characteristics.



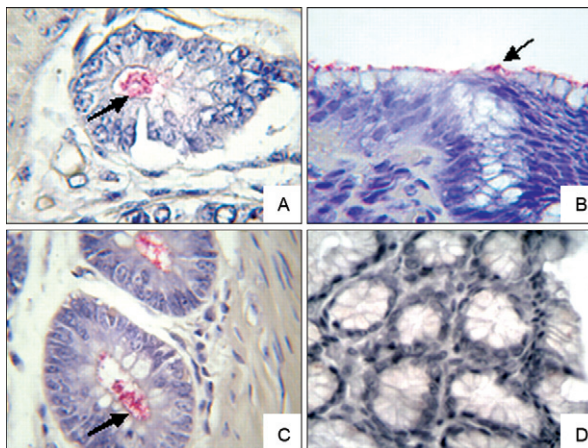

A, B: photomicrograph immunohistochemistry stain (arrows) to *Helicobacter pylori* (1,000X); C: positive control reaction (1,000X); D: negative control reaction (400X).

TABLE II  
Methods for detecting *Helicobacter* sp.  
in samples of primates investigated

Test	IHQ positive	IHQ negative	Total
Gram-positive	10	9	19
Gram-negative	2	19	21
Total	12	28	40

MacNemar test by exact method:  $p$  (B/C) = 0.0654; IHQ: immunohistochemistry.

The histopathological diagnosis using haematoxylin-eosin staining detected the presence of gastric inflammation in eight captive and 13 wild animals. The results from the statistical tests (Fisher exact) showed that the occurrence of gastritis among free-living and captive animals was not significantly different ( $p > 0.05$ ). Therefore, no significant association between gastritis and the presence of HLO infection was verified through either modified Gram staining and/or immunohistochemical methods (Table III).

All of the animals were characterised in terms of their human-type ABO blood group phenotypes (Table IV). No significant association was found between the phenotypes and the presence of bacterial infection (G-test = 2.8924;  $p = 0.4085$ ).

*Expression of the ABH antigens in the gastric mucosa* - In this study, the HLO were observed in the regions of the epithelium on the surface of the gastric mucosa, the surface mucus and in the lumen of the gastric glands. Additionally, when normal and inflamed areas of the gastric mucosa from the same individual were compared, changes in the expression pattern of ABH antigens in areas of inflamed tissue were observed as a loss and/or reduction of the staining intensity (data for the ABH antigenic activity not shown).

**DISCUSSION**

The results of this study are consistent with previous results showing that *Helicobacter* can naturally colonise different primate species (Stadtländer et al. 1998, Solnick et al. 1999, 2003). Previous studies have established infections in New World primates of the genera *Callithrix* and *Saguinus* by new species of the *Helicobacter* genus (Saunders et al. 1999). Recently, Won et al. (2007) described a new species in *C. jacchus*, *H. callitrichis*, which demonstrated that many species of *Helicobacter* are capable of colonising the gastric mucosa of New World primates (Reindel et al. 1999, Mello et al. 2005).

Various methods of histopathological staining are employed for detecting *H. pylori* in humans, such as the silver (Warthin-Starry) and Giemsa stains. In this study, we used the modified Gram staining method because it is widely utilised (Araujo et al. 1993, Pereira et al. 2001, Assumpção et al. 2010) for the detection of bacteria in humans and has also been employed in studies with monkeys (Mackie & O'Rourke 2003).

Indirect immunohistochemistry revealed the presence of specific epitopes for *H. pylori* in 30% of the apes (12/40), while modified Gram staining detected bacteria with the same bacillary morphology as *Helicobacter* in almost half of the animal specimens tested (19/40); thus, new species of this genus might be present in New World primates.

Confirmation of the presence of HLO should not be restricted to a single diagnostic technique and therefore, immunohistochemistry was performed using an antibody specific for *H. pylori*. However, other studies (Loffeld et al. 1991, Jonkers et al. 1997) conducted to test the specificity of this antibody have shown cross-reactivity with the *Campylobacter* sp., a bacterium that does not colonise the gastric environment. Moreover, Reindel et al. (1999) have shown that this antibody cross-reacts with the species *Helicobacter helmanii*, a bacterium normally found in the stomachs of dogs, cats and pigs, which has also been detected in primates (Fox & Lee 1997). Thus, in this study, we cannot exclude the possibility of the presence of this and other species of *Helicobacter* in some of the cases investigated that were detected by the anti-*H. pylori* antibody in the immunohistochemical analysis. Furthermore, other common epitopes that might be shared between *H. pylori* and new species of *Helicobacter*, although not yet identified systematically, could also be recognised by the antibody (Mello et al. 2005).

It was not possible to establish any relationship between inflammation and *Helicobacter* sp. infection because some of the monkeys that were negative by modified

TABLE III

Detection of inflammation of the gastric mucosa and of the *Helicobacter* sp. bacteria by means of Gram-modified and immunohistochemistry methods in the primate study groups

Animals	Gastritis	Detection methods				Total
		Gram+/ IHQ+	Gram+/ IHQ-	Gram-/ IHQ+	Gram-/ IHQ-	
VL	Present	3	3	0	7	13
	Absent	4	1	0	6	11
CAT	Present	2	2	2	2	8
	Absent	1	3	0	4	8
Total	-	10	9	2	19	40

CAT: captivity; IHQ: immunohistochemistry; VL: wild-living.

TABLE IV

Phenotypes of the ABO blood groups in the species studied

Species	ABO phenotypes			
	A	B	AB	O
<i>Callithrix jacchus</i> , <i>Mico humeralifer</i> , <i>Pithecia irrorata</i> , <i>Saguinus inustus</i> , <i>Saguinus fuscicollis</i>	12	-	-	-
<i>Alouatta nigerrima</i> , <i>Aotus infulatus</i> , <i>Saimiri vanzolinii</i>	-	5	-	-
<i>Cacajao melanocephalus</i>	1	-	1	-
<i>Callicebus hoffmanni</i>	1	-	1	-
<i>Cebus albifrons</i>	1	1	-	-
<i>Cebus apella</i>	3	3	1	2
<i>Saimiri sciureus</i>	3	1	4	-
Total	21	10	7	2

Gram staining and/or immunohistochemical analysis had gastric inflammation. Therefore, it is rational to conclude that the helicobacteriosis in the gastric mucosa of these primates is not a primary factor for inducing an inflammatory response. Furthermore, in the stomach lesions of the monkey species investigated, an infiltrate of mononuclear cells and the presence of lymphoid follicles was not common. Thus, the observed inflammation might be associated with other etiological factors (Khanolkar-Gaitonde et al. 2000) because gastritis origins are of a multifactorial nature. For example, both wild and captive primates suffer from stress induced by the maintenance of the colony's social hierarchy, a known factor in the onset of gastritis (Tamashiro et al. 2005).

There was no association detected between the genetic markers for the ABO blood group system phenotypes and bacterial infection or the inflammatory process. However, previous studies have demonstrated that various *H. pylori* strains might be associated with specific fucosylated ABH antigens in the gastric tissue of both human and non-human primates (Mahdavi et al. 2002, Aspholm-Hurtig et al. 2004, Lindén et al. 2004, Styer et al. 2010). However, the expression of these ABH antigens was reduced in the gastric mucosa of some of the animals in this study, which suggests that the inflammation and other associated infections might affect the tissue densities of specific ABH antigens, which *H. pylori* uses as receptors and therefore influence susceptibility to this infection. Notably, the small sampling number reduced the efficacy of the test and the relationship between the susceptibility of the host and the pathogen was statistically insignificant.

Non-human primates, especially those from the Old World, have been used as models for the study of various infectious diseases in humans because they are also susceptible to many pathogens. This susceptibility is associated with the evolutionary relationship within the primate order. The results of this study seem to indicate that various species of New World monkeys have similar risks for natural infection by the *Helicobacter* sp. Thus, this study provides a comparative analysis of the *Helicobacter* infection between human and non-human primates that results in the identification of new species in these hosts and increases our understanding of the pathogenic mechanisms of helicobacteriosis.

#### ACKNOWLEDGEMENTS

To the various participating institutions represented by their researchers and technicians, to RDSAM, for ceding primate tissue samples mediated by the technician, Mr. Arlindo de Souza Junior (*in memoriam*), an employee of UFPA.

#### REFERENCES

- Apoil PA, Roubinet F, Despiou S, Mollicone R, Oriol R, Blancher A 2000. Evolution of alpha 2-fucosyltransferase genes in primates: relation between an intronic Alu-Y element and red cell expression of ABH antigens. *Mol Biol Evol* 17: 337-351.
- Araujo MTF, Alves-Junior JM, Araujo RM, Eiko KS 1993. Frequency of *Helicobacter pylori* in gastric cancer patients in Belém, Pará, Brazil. *Arq Bras Cir Dig* 8: 92-95.
- Aspholm-Hurtig M, Dailide G, Lahmann M, Kalia A, Ilver D, Roche N, Vikström S, Sjöström R, Lindén S, Bäckström A, Lundberg C, Arnqvist A, Mahdavi J, Nilsson UJ, Velapatiño B, Gilman RH, Gerhard M, Alarcon T, López-Brea M, Nakazawa T, Fox JG, Correa P, Dominguez-Bello MG, Perez-Perez GI, Blaser MJ, Normark S, Carlstedt I, Oscarson S, Teneberg S, Berg DE, Borén T 2004. Functional adaptation of BabA, the *H. pylori* ABO blood group antigen binding adhesin. *Science* 305: 519-522.
- Assumpção MB, Martins LC, Barbosa HPM, Barile KAS, Almeida SS, Assumpção PP, Corvelo TCO 2010. *Helicobacter pylori* in dental plaque and stomach of patients from northern Brazil. *World J Gastroenterol* 16: 3033-3039.
- Atherton JC 2005. The pathogenesis of *Helicobacter pylori*-induced gastro-duodenal diseases. *Annu Rev Pathol* 1: 63-96.
- Ayres M, Ayres Jr M, Ayres AL, Santos AS 2007. BioEstat 5.0. *Aplicações estatísticas nas áreas das ciências biológicas e médicas*, Instituto de Desenvolvimento Sustentável Mamirauá - IDSM/MCT/CNPq, Belém, 324 pp.
- Baskerville A, Newell DG 1988. Naturally occurring chronic gastritis and *C. pylori* infection in the rhesus monkey: a potential model for gastritis in man. *Gut* 29: 465-472.
- Bennett BT, Abee CR, Henrickson R 1998. Bacterial and mycotic diseases. In SV Gibson (ed.), *Nonhuman primates in biomedical research: diseases*, Academic Press, New York, p. 59-102.
- Borén T, Falk P, Roth KA, Larson G, Normark S 1993. Attachment of *Helicobacter pylori* to human gastric epithelium mediated by blood group antigens. *Science* 262: 1892-1895.
- Brigić E, Terzić S, Iljazović E, Cickusić E 2002. Association between chronic gastritis in childhood, *Helicobacter pylori* and ABO blood groups. *Med Arh* 56: 57-58.
- Dubois A, Berg DE, Incecik ET, Fiala N, Heman-Ackah LM, Del Valle J, Yang M, Wirth HP, Perez-Perez GI, Blaser MJ 1999. Host specificity of *Helicobacter pylori* strains and host responses in experimentally challenged nonhuman primates. *Gastroenterology* 116: 90-96.
- Dubois A, Fiala N, Heman-Ackah LM, Drazek ES, Tarnawski A, Fishbein WN, Perez-Perez GI, Blaser MJ 1994. Natural gastric infection with *Helicobacter pylori* in monkeys: a model for spiral bacteria infection in humans. *Gastroenterology* 106: 1405-1417.
- Dubois A, Tarnawski A, Newell DG, Fiala N, Dabros W, Stachura J, Krivan H, Heman-Ackah LM 1991. Gastric injury and invasion of parietal cells by spiral bacteria in rhesus monkeys. Are gastritis and hyperchlorhydria infectious diseases? *Gastroenterology* 100: 884-891.
- Fox JG, Lee A 1997. The role of *Helicobacter* species in newly recognized gastrointestinal tract diseases of animals. *Lab Anim Sci* 47: 222-255.
- Fox LC, Gigli E, De La Rasilla M, Fortea J, Rosas A, Bertranpetit J, Krause J 2008. Genetic characterization of the ABO blood group in Neandertals. *BMC Evol Biol* 8: 342.
- Haqqani MT 2001. Acridine orange stain in the histological identification of *Helicobacter pylori*. *J Clin Pathol* 54: 734.
- Henry M 2001. Molecular diversity in the biosynthesis of GI tract glycoconjugates. A blood-group-related chart of microorganism receptors. *Transfus Clin Biol* 8: 226-230.
- Hucker GJ 1921. A new modification and application of the Gram stain. *J Bacteriol* 6: 395-397.
- Ito N, Nishi K, Nakajima M, Okamura Y, Hirota T 1990. Relationship between lectin binding properties and the expression of blood group ABH antigens in vascular endothelia and red blood cells from 18 primate species. *Histochem J* 22: 113-118.

- Jonkers D, Stobberingh E, De Bruine A, Arends JW, Stockbrugger R 1997. Evaluation of immunohistochemistry for the detection of *Helicobacter pylori* in gastric mucosal biopsies. *J Infect* 35: 149-154.
- Kanbay M, Gür G, Arslan H, Yilmaz U, Boyacioglu S 2005. The relationship of ABO blood group, age, gender, smoking and *Helicobacter pylori* infection. *Dig Dis Sci* 50: 1214-1217.
- Khanolkar-Gaitonde SS, Reubish GK JR, Lee CK, Stadtländer CT 2000. Isolation of bacteria other than *Helicobacter pylori* from stomachs of squirrel monkeys (*Saimiri* spp) with gastritis. *Dig Dis Sci* 45: 272-280.
- Lindén S, Borén T, Dubois A, Carlstedt I 2004. Rhesus monkey gastric mucins: oligomeric structure, glycoforms and *Helicobacter pylori* binding. *Biochem J* 79: 765-775.
- Loffeld RJ, Stobberingh E, Flendrig JA, Arends JW 1991. *Helicobacter pylori* in gastric biopsy specimens. Comparison of culture, modified giemsa stain and immunohistochemistry. A retrospective study. *J Pathol* 165: 69-73.
- Lundström AM, Sundaeus V, Bölin I 2001. The 26-kilodalton, AhpC homologue, of *Helicobacter pylori* is also produced by other *Helicobacter* species. *Helicobacter* 6: 44-54.
- Mackie JT, O'Rourke JL 2003. Gastritis associated with *Helicobacter*-like organisms in baboons. *Vet Pathol* 40: 563-566.
- Mahdavi J, Sondén B, Hurtig M, Olfat FO, Forsberg L, Roche N, Angstrom J, Larsson T, Teneberg S, Karlsson KA, Altraja S, Wadström T, Kersulyte D, Berg DE, Dubois A, Petersson C, Magnusson KE, Norberg T, Lindh F, Lundskog BB, Arnqvist A, Hammarström L, Borén T 2002. *Helicobacter pylori* SabA adhesin in persistent infection and chronic inflammation. *Science* 297: 573-578.
- Martins LC, Corvelo TCO, Oti HT, Loiola RSP, Aguiar DC, Barile KAS, Amaral RK, Barbosa HP, Fecury AA, Souza JT 2006. ABH and Lewis antigen distributions in blood, saliva and gastric mucosa and *H. pylori* infection in gastric ulcer patients. *World J Gastroenterol* 12: 1120-1124.
- Mello MF, Monteiro AB, Fonseca EC, Pissinatti A, Ferreira AM 2005. Identification of *Helicobacter* sp. in gastric mucosa from captive marmosets (*Callithrix* sp.; *Callitrichidae*, primates). *Am J Primatol* 66: 111-118.
- Pedal IV, Reichert W, Corvelo TCO 1989. Das Samenbläschenepithel Lewis-positiver Individuen sezerniert Lea in sialylierter Form. In *Beiträge zur gerichtlichen Medizin Wien*, vol. 42, Institut für Rechtsmedizin der Universität Heidelberg, Heidelberg, p. 154-158.
- Pereira LPLB, Waisberg J, André EA, Zanoto A, Mendes JP, Soares HP 2001. Detection of *Helicobacter pylori* in gastric cancer. *Arq Gastroenterol* 38: 240-235.
- Reindel JF, Fitzgerald AL, Breider MA, Gough AW, Yan C, Mysore JV, Dubois A 1999. An epizootic of lymphoplasmacytic gastritis attributed to *Helicobacter pylori* infection in cynomolgus monkeys (*Macaca fascicularis*). *Vet Pathol* 36: 1-13.
- Rodrigues RV, Corvelo TC, Ferrer MT 2007. Seroprevalence of *Helicobacter pylori* infection among children of different socioeconomic levels in Porto Velho, state of Rondônia. *Rev Soc Bras Med Trop* 40: 550-554.
- Saunders KE, Shen Z, Dewhirst FE, Paster BJ, Dangler CA, Fox JG 1999. Novel intestinal *Helicobacter* species isolated from cottontop tamarins (*Saguinus oedipus*) with chronic colitis. *J Clin Microbiol* 37: 146-151.
- Solnick JV, Canfield DR, Yang S, Parsonnet J 1999. The rhesus monkey (*Macaca mulatta*) model of *Helicobacter pylori*: noninvasive detection and derivation of specific pathogen free monkeys. *Lab Anim Sci* 49: 197-201.
- Solnick JV, Chang K, Canfield DR, Parsonnet J 2003. Natural acquisition of *Helicobacter pylori* in newborn rhesus macaques. *J Clin Microbiol* 41: 5511-5516.
- Stadtländer CT, Gangemi JD, Stutzenberger FJ, Lawson JW, Lawson BR, Khanolkar SS, Elliott-Raynor KE, Farris HE JR, Fulton LK, Hill JE, Huntington FK, Lee CK, Monath TP 1998. Experimentally induced infection with *Helicobacter pylori* in squirrel monkeys (*Saimiri* spp): clinical, microbiological and histopathologic findings. *Lab Anim Sci* 48: 303-309.
- Styer CM, Hansen LM, Cooke CL, Gundersen AM, Choi SS, Berg DE, Benghezal M, Marshall BJ, Peek RM JR, Borén T, Solnick JV 2010. Expression of the BabA adhesion during experimental infection with *Helicobacter pylori*. *Infect Immun* 78: 1593-1600.
- Tamashiro KKL, Nguyen MMN, Sakai RR 2005. Social stress: from rodents to primates. *Front Neuroendocrin* 26: 27-40.
- Won YS, Vandamme P, Yoon JH, Park YH, Hyun BH, Kim HC, Itoh T, Tanioka Y, Choi YK 2007. *Helicobacter callitrichis* sp. nov., a novel *Helicobacter* species isolated from the feces of the common marmoset (*Callithrix jacchus*). *FEMS Microbiol Lett* 271: 239-244.