

# Osteoarticular Tuberculosis of the Knee as a Unique Presentation in a 10-month-old Infant: A Rare Case of a Commonly Delayed Diagnosis

## *Tuberculose osteoarticular do joelho como apresentação única em lactente de 10 meses: Um caso raro de diagnóstico comumente tardio*

Carlos Gottschalk<sup>1</sup> Emanuela da Rocha Carvalho<sup>1,2</sup>

<sup>1</sup>Departamento de Pediatria da Universidade Federal de Santa Catarina, Florianópolis, SC, Brazil

<sup>2</sup>Departamento de Infectologia Pediátrica do Hospital Infantil Joana de Gusmão, Florianópolis, SC, Brazil

**Address for correspondence** Carlos Mota Gottschalk, MD, Universidade Federal de Santa Catarina, Florianópolis, SC, Brazil (e-mail: carlos.gottschalk88@gmail.com).

Rev Bras Ortop 2024;59(Suppl S1):e56–e59.

### Abstract

Osteoarticular tuberculosis of the knee is an uncommon disease presentation, especially in children under 1 year old. Diagnosis based on classic methods (such as culture and anatomopathological examination) is a challenge due to the paucibacillary characteristic of the infection. Risk factors include contact with individuals with bacilliferous tuberculosis, living in a region with high disease prevalence, and pediatric age group. We describe a case of chronic monoarthritis caused by *Mycobacterium tuberculosis* and intermittent inflammatory manifestations in a 10-month-old male patient with no extra-articular symptoms and no history of contact with bacilliferous tuberculosis. The culture was negative, and the anatomopathological examination was inconclusive for the etiologic agent. The detection of traces of *M. tuberculosis* DNA by a rapid molecular test (GeneXpert) based on the polymerase chain reaction technique established the diagnosis. The treatment consisted of antituberculosis drugs and led to complete resolution of the clinical-radiographic picture. This case emphasizes the importance of considering tuberculosis in the initial differential etiologic diagnoses of arthritis and, therefore, the need for an early, specific investigation, even when the clinical suspicion is not high.

### Keywords

- ▶ arthritis
- ▶ knee joint
- ▶ tuberculosis, osteoarticular

Study carried out at the Hospital Infantil Joana de Gusmão – SES, Florianópolis, SC, Brazil

### Introduction

Tuberculosis is an infectious disease caused by the bacillus *Mycobacterium tuberculosis*. It is a major cause of death by a single organism and one of the 10 most important causes of death worldwide.<sup>1</sup> Brazil is deemed endemic and a priority

received  
November 26, 2021  
accepted  
March 14, 2022

DOI <https://doi.org/10.1055/s-0042-1748944>.  
ISSN 0102-3616.

© 2022. The Author(s).

This is an open access article published by Thieme under the terms of the Creative Commons Attribution 4.0 International License, permitting copying and reproduction so long as the original work is given appropriate credit (<https://creativecommons.org/licenses/by/4.0/>).  
Thieme Revinter Publicações Ltda., Rua do Matoso 170, Rio de Janeiro, RJ, CEP 20270-135, Brazil

## Resumo

A tuberculose osteoarticular do joelho é uma apresentação incomum da doença, especialmente em crianças com menos de 1 ano de idade. A característica paucibacilar da infecção torna o diagnóstico um desafio, levando em consideração métodos mais clássicos como a cultura e o anatomopatológico. Os fatores de risco são contato com indivíduos com tuberculose bacilífera, estar em uma região de alta prevalência, e populações pediátricas. O presente relato descreve um caso de monoartrite por *Mycobacterium tuberculosis*, de curso crônico e manifestações inflamatórias intermitentes em um paciente masculino de 10 meses, sem sintomatologia extra-articular e sem história de convívio ou contato prévio com tuberculose bacilífera. A cultura foi negativa e o exame anatomopatológico foi inconclusivo para o agente etiológico e o diagnóstico foi realizado pela detecção de traços de DNA de *M. tuberculosis* no teste rápido molecular (GeneXpert), utilizando a técnica da reação em cadeia da polimerase. O tratamento foi realizado com medicamentos antituberculose e houve resolução completa do quadro clínico-radiográfico. Este caso enfatiza a importância de considerar a tuberculose como parte dos diagnósticos etiológicos diferenciais iniciais das artrites e, portanto, a necessidade da investigação precoce específica a esta bactéria, ainda que a suspeição clínica não seja elevada.

## Palavras-chave

- articulação do joelho
- artrite
- tuberculose osteoarticular

for disease control because it is among the 30 countries with the highest tuberculosis burden around the globe.<sup>1</sup> Arthritis is a rare form of tuberculosis, with an incidence ranging from 1 to 2% of the general population and the pediatric age group.<sup>2</sup> Diagnosis is often delayed due to the non-specificity of clinical-radiographic aspects and complex identification of the etiologic agent, increasing the chances of complications.<sup>2,3</sup> Considering the rarity of the presentation and the importance of an early diagnosis, we present this observational, descriptive study as a case report of knee joint tuberculosis. The child's guardian consented with the study, which was approved by the ethics committee.

## Case report

A 10-month-old male child, accompanied by his parents, presented to the orthopedic emergency of a tertiary hospital on June 8, 2018, with a history of pain, movement limitation, and intermittent swelling in the right knee for 6 months. During this period, further investigation excluded septic arthritis, and there was suspicion of a rheumatologic cause. The vaccination schedule was up to date. Family members denied fever, chills, cough, weight loss, or respiratory or systemic symptoms.

The patient was referred to the rheumatology outpatient clinic. There was only mild discomfort in the right knee, sporadic quarterly episodes of edema and movement limitation, and no other complaints. The rheumatological markers were negative, with a slight increase in the erythrocyte sedimentation rate (ESR) and C-reactive protein (CRP) levels, as shown in ► **Box 1**. On January 24, 2018, a magnetic resonance imaging (MRI) of the right knee revealed significant joint effusion, synovitis, lymph node enlargement in the posterior region, and subcutaneous edema on the anterior surface. ► **Boxes 2** and **3** describe the radiological evolution.

In this scenario, a probable diagnosis was juvenile idiopathic arthritis. The immunosuppressive treatment consisted of methotrexate, along with local steroid infiltrations during exacerbations. This clinical picture remained for 20 months despite increased drug dosage and administration of cyclosporine. Due to recent availability, the patient underwent a tuberculin skin test (with purified protein derivative, PPD) on February 3, 2020; the positive result (17 mm) led to the suspicion of tuberculosis. There was no identification of contact with bacilliferous tuberculosis. On February 17, 2020, an MRI showed persistent joint effusion, synovitis, and lymph node enlargement, now accompanied by oval formations (► **Fig. 1**). An open biopsy performed on March 10,

**Box 1** Evolution of inflammatory markers (erythrocyte sedimentation rate [ESR] and C-reactive protein [CRP])

Date	ESR	CRP
December 12, 2017	33	0
December 14, 2017	18	0
December 21, 2017	60	43.92
February 1, 2018	7	0.6
June 7, 2018	30	9.2
December 11, 2018	30	0.8
February 26, 2019	15	0.4
June 7, 2019	15	0.001
August 21, 2019	10	0.001
October 9, 2019	15	1.67
November 29, 2019	13	0.25
January 28, 2020	22	6.31
February 6, 2020	55	11
February 27, 2020	25	2.9

**Box 2** Radiological evolution at right knee ultrasound

Date	Right knee ultrasound
December 09, 2016	Synovial thickening stretching the suprapatellar synovial recess. Enlarged lymph nodes in the popliteal fossa.
December 12, 2017	Heterogeneous joint effusion associated with synovial thickening. Enlarged lymph nodes in the popliteal fossa.
April 27, 2018	Moderate joint effusion associated with synovial thickening, consistent with synovitis. Lymph nodes in the popliteal fossa
July 27, 2019	Presence of small/moderate joint effusion associated with synovial thickening, with no defined flow on Doppler evaluation.



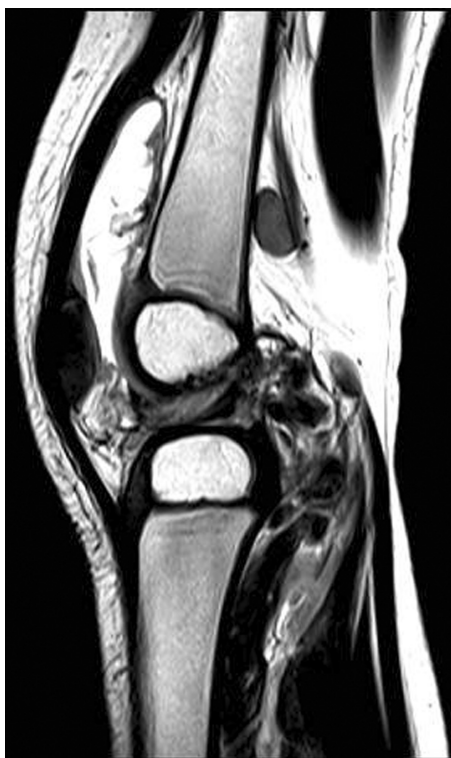

**Fig. 1** Sagittal, T1-weighted magnetic resonance image of the right knee (February 17, 2020) showing joint effusion, synovitis, enlarged lymph nodes, and oval formations in the posterior region.

2020, revealed granulomatous tissue. Culture results were negative. The GeneXpert molecular test identified traces of *M. tuberculosis* DNA. Treatment consisted of dispersible tablets recommended by the Ministry of Health for children younger than 10 years old, with the administration of isoniazid and rifampicin for 12 months, plus pyrazinamide during the first 2 months. Symptomatic resolution occurred 2 months after the beginning of treatment, and an MRI on

**Box 3** Radiological evolution at right knee magnetic resonance imaging

Date	Right knee magnetic resonance imaging
January 24, 2018	Significant joint effusion with exuberant synovial thickening and contrast enhancement consistent with synovitis. Lymph nodes in the posterior region of the knee; the largest lymph node measures 1.1 × 1.7 cm. Edema in the subcutaneous tissue on the anterior aspect of the knee.
February 17, 2020	Large joint effusion with extensive synovitis and oval formations surrounded by inflammatory changes on the posterior aspect of the knee, in close contact with the joint capsule. In addition, there is adjacent lymph node enlargement and advanced popliteal tenosynovitis. These findings indicate septic arthritis, but they are not specific; consider reactivation of juvenile idiopathic arthritis as a differential diagnosis.
August 23, 2021	Complete resolution of joint effusion and synovitis compared to the previous examination. Resolution of lymph node enlargement in the popliteal fossa. There is a small, focal change in the subchondral bone signal in the load-bearing zone of the lateral femoral condyle, with a non-specific appearance; this finding must be followed-up per physician's discretion.

August 23, 2021, showed radiological improvement of the lesions (► **Fig. 2**).

**Discussion**

This case demonstrates the importance of tuberculosis as a differential diagnosis of arthritis, the challenges of identifying the etiologic agent, and the need for its early investigation to avoid severe sequelae and deformities.

Involvement occurs by direct invasion of the joint space by *M. tuberculosis*, followed by lymphohematogenous dissemination resulting from a latent primary infection or caused by an inflammatory reaction in an extraarticular focus.<sup>2</sup> The clinical picture features episodes of pain, edema, and decreased joint range of motion with partial or complete resolution within weeks, and no systemic manifestations. The insidious course and intermittent symptoms make the clinical picture indistinguishable from other forms of sub-acute or chronic arthritis.<sup>2,4</sup>



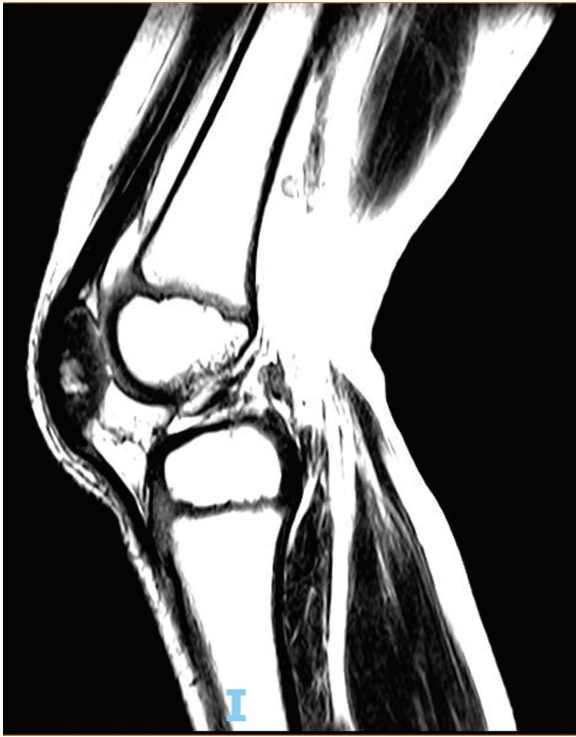

**Fig. 2** Sagittal, T1-weighted magnetic resonance image of the right knee (August 23, 2021) showing no abnormalities after tuberculosis treatment.

Laboratory findings include a slight increase in inflammatory markers, such as CRP and ESR.<sup>2</sup> The ultrasonography identified joint effusion and assisted in specimen collection. An MRI provides a more detailed analysis, potentially indicating bone marrow lesions, joint effusion, synovitis, bone or cartilaginous erosions, and joint space reduction.<sup>5</sup> Radiographic evolution consists of local osteopenia and potential soft-tissue edema, progressing to one or more areas of bone erosion; eventually, there is joint space reduction, with or without anatomical disorganization. This sequence relates to the duration of the disease and the patient's immune response.<sup>6</sup>

An aspiration puncture or biopsy is often required because of the clinical limitation and the lack of supplementary tests.<sup>2,3,7</sup> Traditionally, observation of caseous granuloma in histological analysis or a positive culture confirms the diagnosis. *M. tuberculosis* identification using classical methods is difficult due to the paucibacillary feature of the extrapulmonary manifestations, challenges in lesion access, and the limited amount of specimen. Tests based on polymerase chain reaction techniques, such as the fast molecular test, have shown high diagnostic efficiency due to speed and good sensitivity regardless of the specimen.<sup>7,8</sup> The tuberculin skin test is positive in most immunocompetent patients with tuberculosis-related arthritis. Despite being a simple procedure, it is essential and should be part of the initial investi-

gation of arthritis, especially in endemic regions. In our case, the late performance of this test was due to a short supply of PPD from 2014 to 2018.<sup>9</sup>

Most patients respond well to early treatment. The treatment is surgical for severe cases with significant joint space reduction or major anatomical alterations. For children under 10 years old, the currently indicated regimen consists of isoniazid, rifampicin, and pyrazinamide administration for 2 months, followed by isoniazid and rifampicin for 10 months as maintenance treatment. Drugs are given as dispersible tablets to improve therapeutic adherence.<sup>10</sup> Local symptoms usually regress completely after 2 months of treatment, and a radiographic improvement is noticeable in about 6 weeks.

Knee arthritis is an uncommon presentation of extrapulmonary tuberculosis in infants. Diagnosis is difficult and often late due to the non-specific clinical picture and supplementary test results. Non-surgical treatment is effective in the early stages of the disease. To avoid serious complications of the disease, tuberculosis should be part of the early differential diagnosis of arthritis.

#### Financial Support

There was no financial support from public, commercial, or non-profit sources.

#### Conflict of Interests

The authors declare no conflict of interests.

#### References

- 1 World Health Organization. Global Tuberculosis Report 2020. Geneva, Switzerland;2020
- 2 Carender CN, Akoh CC, Kowalski HR. Mycobacterium Tuberculosis Monoarthritis of the Knee in Children: A Case Report. Iowa Orthop J 2018;38:17–23
- 3 Hoffman EB, Allin J, Campbell JA, Leisegang FM. Tuberculosis of the knee. Clin Orthop Relat Res 2002;(398):100–106
- 4 Al-Matar MJ, Cabral DA, Petty RE. Isolated tuberculous monoarthritis mimicking oligoarticular juvenile rheumatoid arthritis. J Rheumatol 2001;28(01):204–206
- 5 Teo HE, Peh WC. Skeletal tuberculosis in children. Pediatr Radiol 2004;34(11):853–860
- 6 Kerri O, Martini M. Tuberculosis of the knee. Int Orthop 1985;9(03):153–157
- 7 Enache SD, Pleșea IE, Anușca D, Zaharia B, Pop OT. Osteoarticular tuberculosis—a ten years case review. Rom J Morphol Embryol 2005;46(01):67–72
- 8 Shen Y, Yu G, Zhong F, Kong X. Diagnostic accuracy of the Xpert MTB/RIF assay for bone and joint tuberculosis: A meta-analysis. PLoS One 2019;14(08):e0221427
- 9 Tribunal de Contas da União (TCU). Relatório de Inspeção (RI): 00746120178. Disponível em: <https://tcu.jusbrasil.com.br/jurisprudencia/499590198/relatorio-de-inspecao-ri-746120178/inteiro-teor-499590231>
- 10 Brasil. Ministério da Saúde. Secretaria de Vigilância em Saúde. Manual de recomendações para o controle da tuberculose no Brasil. Brasília (DF): Ministério da Saúde; 2019